# CASE REPORT



**Open Access** 

# Branchio-Oto-Renal Syndrome (BOR) associated with focal glomerulosclerosis in a patient with a novel *EYA1* splice site mutation

Maddalena Gigante<sup>1\*</sup>, Marilena d'Altilia<sup>1</sup>, Eustacchio Montemurno<sup>2</sup>, Sterpeta Diella<sup>1</sup>, Francesca Bruno<sup>1</sup>, Giuseppe S Netti<sup>1</sup>, Elena Ranieri<sup>1</sup>, Giovanni Stallone<sup>1</sup>, Barbara Infante<sup>1</sup>, Giuseppe Grandaliano<sup>1</sup> and Loreto Gesualdo<sup>2</sup>

# Abstract

**Background:** Branchio-oto-renal (BOR) syndrome is an autosomal dominant disorder characterized by branchial, ear, and renal anomalies. The most common gene mutated in BOR patients is *EYA1*, the human homolog of the Drosophila eyes absent gene, while mutations in *SIX1* gene, the human homolog of sine oculis, encoding a DNA binding protein interacting with EYA1, have been reported less frequently. Recently, mutations in another SIX family member, *SIX5*, have been described in BOR patients, however, this association has not been confirmed by other groups.

**Case presentation:** In this study, we have clinically and genetically characterized a proband that displayed hearing loss, pre-auricular pits, branchial fistulae, hypoplasia of the left kidney, bilateral mild hydronephrosis, progressive proteinuria and focal glomerulosclerosis. Mutational analysis of *EYA1* gene revealed a novel splice site mutation, c.1475 + 1G > C, that affects *EYA1* splicing and produces an aberrant mRNA transcript, lacking exon 15, which is predicted to encode a truncated protein of 456 aa.

**Conclusion:** This report provided the functional description of a novel *EYA1* splice site mutation and described for the first time a case of BOR syndrome associated with the atypical renal finding of focal glomerulosclerosis, highlighting the importance of molecular testing and detailed clinical evaluation to provide accurate diagnosis and appropriate genetic counselling.

Keywords: BOR syndrome, EYA1, Focal Glomerulosclerosis, Mutational analysis, RNA analysis

# Background

Branchio-oto-renal (BOR) syndrome (MIM 113650) is an autosomal dominant disorder characterized by branchial, ear, and renal anomalies. This syndrome occurs with a frequency of approximately 1:40,000 in the general population and it is found in about 2% of profoundly deaf children [1]. The major clinical signs are hearing loss, branchial fistulae and pre-auricular pits, malformations of the external ear, auditory canal and mid or inner ear, and renal anomalies ranging from hypoplasia to bilateral renal agenesis [2]. Other associated clinical manifestations, although less frequent, include facial and palate anomalies, lacrimal duct aplasia and cataracts. In the absence of renal anomalies, it is defined as Branchio-oto syndrome (BO, MIM 601653) [3].

The most common gene mutated in BOR patients is *EYA1* (eyes absent homolog 1; MIM 601653) [4], the human homolog of the Drosophila eyes absent gene. Over 130 different *EYA1* disease-causing mutations, resulting in either BOR or branchial-otic syndrome (BO), have been published [5-10]. The vertebrate EYA gene family comprises four transcriptional activators that ensure normal branchial arch and epibranchial placode formation and sensory neurogenesis, including hair cell and neuron formation in the inner ear [11,12]. In the kidney, *EYA1* is a



© 2013 Gigante et al.; licensee BioMed Central Ltd. This is an Open Access article distributed under the terms of the Creative Commons Attribution License (http://creativecommons.org/licenses/by/2.0), which permits unrestricted use, distribution, and reproduction in any medium, provided the original work is properly cited.

<sup>\*</sup> Correspondence: mgigante@medicina.unifg.it

<sup>&</sup>lt;sup>1</sup>Department of Medical and Surgical Sciences, University of Foggia, Foggia, Italy

Full list of author information is available at the end of the article

patterning gene essential for early metanephric mesenchyme development [13].

Mutations in SIX1 gene (MIM 601295), the human homolog of sine oculis, encoding a DNA binding protein that interacts with EYA1, have also been associated with BOR syndrome although less frequently than EYA1 mutations [14,15]. Recently, mutations in another SIX family member, SIX5 (MIM 610896), have been reported in patients with BOR syndrome [16]. SIX5 homologous interacts with eya-1 in Caenorhabditis elegans. However, the association of SIX5 mutations with BOR syndrome has not been confirmed by other groups and the pathogenetic role of some SIX5 mutations was reconsider. BOR syndrome has high penetrance, but incomplete and variable expressivity. The genetic heterogeneity and the spectrum of phenotypes associated with different mutations make the diagnosis of BOR sometimes difficult. Thus, molecular analysis would be a valuable and useful tool for the confirmation of a clinical diagnosis. Here, we report the clinical and genetic diagnosis of an Italian patient with BOR syndrome associated with focal segmental glomerulosclerosis and a novel EYA1 splice site mutation.

## **Case presentation**

#### Patient and clinical data

A 27-year old Caucasian man, referred to our Division in November 2008, underwent to a renal biopsy because of progressive proteinuria. The patient had a history of congenital hearing impairment. At the age of 9 years, he underwent a corrective surgery of pre-auricular fistulae and lateral fistulae of the neck. At the same time, he was discovered to have a right auricular malformation, for which he had a new surgery at the age of 10 years. Urinary anomalies were first discovered at the age of 21 years. No cases of deafness, renal diseases, or branchial fistulae were reported in the patient's family. Clinical examination showed surgical scars of the pre-existing fistulae in preauricular site and on both sides of the neck (Figure 1A, B). A CT scan revealed a complex dysplasia of external, middle and inner ear, with ossicular dislocation, abnormal stapedial-ovalar ratio, dysplasic vestibule and incomplete development of the cochlea of both ears. The external auditory canals were asymmetric. Audiometric exams showed a bilateral, mostly conductive hearing loss. Laboratory values showed serum creatinine of 0.9 mg/dL with a creatinine clearance of 130.6 mL/min and a proteinuria of 2.5 g/day without microhematuria. Renal ultrasound showed hypoplasia of the left kidney and bilateral mild hydronephrosis, even if the cistography did not show signs of vesicoureteral reflux. The renal biopsy was performed with histological pattern compatible with focal glomerulosclerosis (Figure 1C, D). IgM and C3 deposits were focally positive.

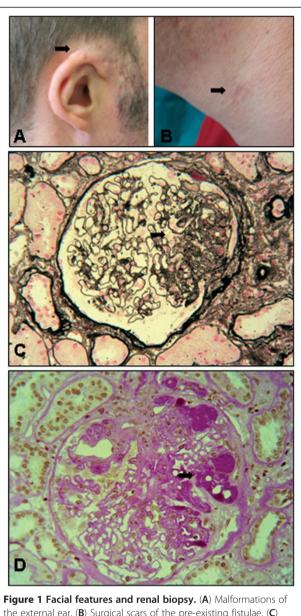

**Figure 1 Facial reatures and renal biopsy.** (A) Malformations of the external ear. (**B**) Surgical scars of the pre-existing fistulae. (**C**) Light microscopy on renal biopsy (Jones' silver stain, x400 magnification) showing focal glomerulosclerosis (*arrow*). (**D**) Light microscopy on renal biopsy (PAS stain, x400 magnification) showing focal glomerulosclerosis (*arrow*).

#### Analysis of EYA1 gene

This study have been performed in accordance with the Declaration of Helsinki and was approved by the Ethical Committee of University Hospital in Foggia. Informed consent for genetic studies was obtained from proband and all family members. Genomic DNA was purified from peripheral blood samples of proband and all available family members (two siblings and father), using standard procedures. Mutational analysis of *EYA1* gene (NM\_000503.4; GeneID: 2138) was performed by polymerase chain reaction (PCR) and bidirectional sequencing of the coding

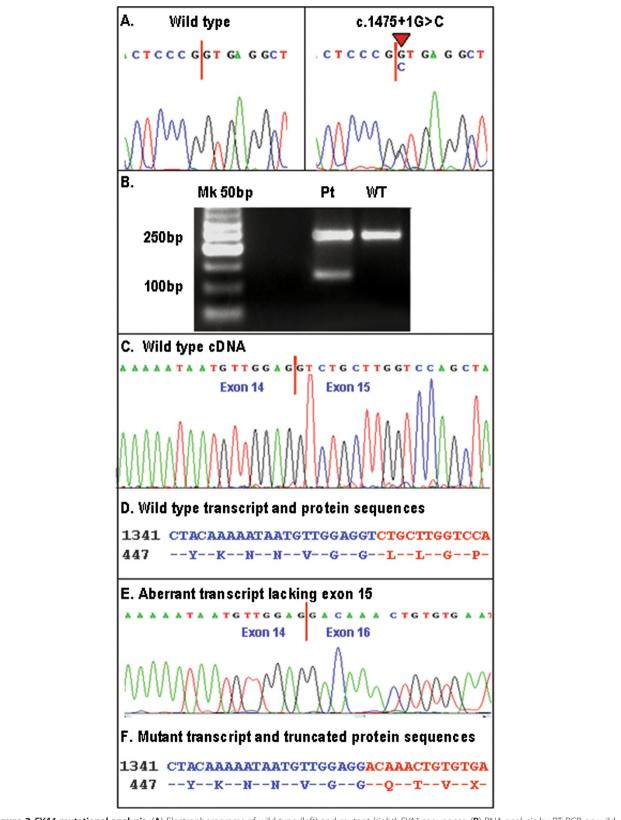

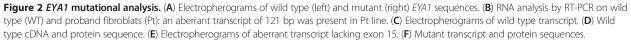

exons and intron/exon flanking regions. EYA1 flanking intronic primers were designed using primer3 program (http://primer3.wi.mit.edu/). PCR products were sequenced using the Big Dye Terminator v3.1 cycle sequencing kit on 3130 Genetic Analyzer (Life Technologies, Ltd). EYA1 mutation was named according to Human Genome Variation Society recommendations (www.hgvs.org/ mutnomen). The potential effect of splice site mutation on mRNA splicing was analyzed using Splice Site Prediction server (http://www.fruitfly.org/seq\_tools/splice.html). A skin biopsy was performed in order to get fibroblasts for RNA analysis. Total RNA was extracted from normal and proband's cultured skin fibroblasts by Oiagen's RNA Mini Kit (Qiagen) and cDNA was synthesized using High-Capacity cDNA Reverse Transcription Kit (Life Technologies, Ltd). RT-PCR and sequencing analysis were performed by specific primer pairs (F: 5'-CCGCTA CAGACGGGTAAAAG-3'; R: 5'-CCCATACAGCAGGAC TTTCG-3') surrounding the region of exon 15.

Sequence analysis of proband revealed a novel EYA1 heterozygous mutation in the donor splice site of exon 15, c.1475 + 1G > C (Figure 2A), which was absent in siblings, father and 100 healthy controls. Mother blood sample was not available. Splice Site Prediction server (http://www. fruitfly.org/seq\_tools/splice.html) showed that this change affects heavily the predicted efficiency of the intron 15 splice donor site (score from 0.98 to 0.00). RNA was extracted from normal and proband's cultured skin fibroblasts and cDNA was synthesized to identify EYA1 aberrant transcripts. cDNA analysis showed that c.1475 + 1G >C mutation affects EYA1 splicing, producing an aberrant PCR product of 119 bp lacking exon 15 (Figure 2B, E) respect to the wild type fragment of 241 bp (Figure 2B, C). The aberrant transcript is predicted to encode an EYA1 truncated protein of 456 aa (Figure 2E) compared to wild type protein of 592 aa (Figure 2D).

# Conclusions

BOR syndrome was first described in 1975 by Melnick *et al.* and it is characterized by hearing loss, renal anomalies and branchial cysts or fistulae [17]. Renal abnormalities are present in 66% of affected individuals, and about 6% of them progress to renal failure. Major renal alterations include monolateral renal agenesis, monolateral or bilateral hypodisplasia and hydronephosis caused by ureteropelvic obstruction or vesicoureteral reflux [2].

We report here a case of BOR syndrome presenting typically with bilateral conductive hearing loss, associated with a complex dysplasia of external, middle and inner ear; pre-auricular pits; branchial fistulae; hypoplasia of the left kidney; bilateral mild hydronephrosis and progressive proteinuria associated with atypical renal histological pattern compatible with focal glomerulosclerosis (Figure 1). However, in the absence of overt nephrotic syndrome, we can not exclude a form of secondary focal glomerulosclerosis, due to obstructive uropathy related to the presence of left renal hypoplasia. Mutational analysis of EYA1 gene revealed a novel EYA1 splice site mutation, c.1475 + 1G > C, in the donor site of exon 15. RNA analysis on skin biopsy sample showed that this mutation affects EYA1 splicing, producing an aberrant mRNA transcript, lacking exon 15, that is predicted to encode an EYA1 truncated protein of 456 aa respect to the wild type protein of 592 aa (Figure 2). The transcriptional effects of EYA1 mutations are often unknown due to the difficulty of obtaining appropriate samples for RNA analysis. To date, EYA1 transcript analysis have been reported only for five other patients with BOR syndrome, two of which presented unstable EYA1 transcripts [8] and three aberrant transcripts [15,18]. Clinical features of the latter three patients included renal hypoplasia, similar to our patient with the c.1475 + 1G > C mutation, however focal glomerulosclerosis associated with IgM and C3 positive immunofluorescence was never been reported.

EYA1 is a dual-function transcription factor, with an amino terminal transcriptional co-activator region that interacts with SIX1 and DACH, and a highly conserved 271 aa carboxy terminal Eya Domain (ED) that dephosphorylates SIX1–DACH complexes to switch from repression [14]. *In vivo* analysis showed that ED mutations impaired the catalytic activity (i.e., dephosphorylation) of the EYA1 protein, suggesting that the loss of phosphatase activity may contribute to impaired EYA1 activity and in turn to BOR phenotype [19].

The c.1475 + 1G > C mutation produces an aberrant mRNA transcript that predicts a truncated version of EYA1 protein containing only 135 aa of the conserved carboxyterminal Eya domain. The predicted protein would retain the ability to interact with SIX1-DACH, but would be unable to dephosphorylate such complexes to allow gene activation [14]. In agreement with other reports [8,18], our findings confirm that some mutant EYA1 proteins, lacking or with a disrupted phosphatase domain, might have a dominant-negative gain-of-function activity, suggesting another possible model for the pathogenesis of BOR syndrome, in addition to the previously reported haploinsufficiency model. BOR syndrome is often misdiagnosed or not diagnosed in the presence of mild clinical symptoms [20]. The hearing of BOR children with malformations of the inner ear can be exacerbated by minor environment and playground injuries (i.e., head trauma), as well as nutrition and nephrotoxic drugs might contribute to kidney failure in patients with kidney malformations. Our case is an example of a late diagnosis (27 years) of BOR syndrome, characterized by bilateral conductive hearing loss, bilateral mild hydronephrosis and progressive proteinuria associated with focal glomerulosclerosis. An accurate medical history associated with clinical,

instrumental and genetic analyses lead us to diagnose BOR syndrome, even though a more timely clinical and molecular diagnosis would allow to implement nutritional and lifestyle strategies that would have prevented the most severe effects of BOR syndrome. This case suggests the opportunity of timely researching mutations of *EYA1* gene in patient affected by deafness associated with urinary anomalies and/ or branchial cysts or fistulae.

## Consent

Written informed consent was obtained from the patient for publication of this case report. A copy of the written consent is available for review by the Editor-in-Chief of this journal.

#### Abbreviations

CT: Computerised tomography; PCR: Polymerase chain reaction.

#### Competing interests

The authors declare that they have no competing interests.

#### Authors' contributions

MG carried out molecular genetic studies, analyzed data and drafted the manuscript. Md'A participated in clinical evaluation and drafted the manuscript. EM and SD participated in molecular studies. FB, GSN, GS participated in clinical evaluation; BI participated in the design of the study; ER and GG helped to draft the manuscript; LG participated in design and coordination of study and gave the final approval. All authors read and approved the final manuscript.

#### Authors' information

MG: PhD, Post-graduate school in Medical Genetics, permanent position as Biologist, University of Foggia; Md'A and FB: post-graduate school in Nephrology, University of Foggia; EM: Biologist, University of Bari; SD: laboratory technician, University of Foggia; BI, GSN and GS: MD, Nephrology, University of Foggia; ER: Associate Professor of Clinical Pathology, University of Foggia; GG: Associate Professor of Nephrology, University of Foggia; LG: Full Professor of Nephrology, University of Bari.

#### Acknowledgements

We thank patient and his family members for consent to publish the data. This work was supported in part by grant: "Premio di ricerca Gianluca Montel, 2011/2012" from University of Foggia, awarded to Maddalena Gigante.

#### Author details

<sup>1</sup>Department of Medical and Surgical Sciences, University of Foggia, Foggia, Italy. <sup>2</sup>Department of Emergency and Organ Transplantation, University of Bari, Bari, Italy.

#### Received: 3 December 2012 Accepted: 13 March 2013 Published: 18 March 2013

#### References

- Fraser FC, Sproule JR, Halal F: Frequency of the branchio-oto-renal (BOR) syndrome in children with profound hearing loss. Am J Med Genet 1980, 7:341–349.
- Chen A, Francis M, Ni L, Cremers CW, Kimberling WJ, Sato Y, Phelps PD, Bellman SC, Wagner MJ, Pembrey M, Smith RJH: Phenotypic manifestations of branchio - oto - renal syndrome. *Am J Med Genet* 1995, 58:365–370.
- Vincent C, Kalatzis V, Abdelhak S, Chaib H, Compain S, Helias J, Vaneecloo FM, Petit C: BOR and BO syndromes are allelic defects of EYA1. Eur J Hum Genet 1997, 5:242–246.
- Abdelhak S, Kalatzis V, Heilig R, Compain S, Samson D, Vincent C, Weil D, Cruaud C, Sahly I, Leibovici M, Bitner-Glindzicz M, Francis M, Lacombe D, Vigneron J, Charachon R, Boven K, Bedbeder P, Van RN, Weissenbach J, Petit C: A human homologue of the Drosophila eyes absent gene underlies

branchio-oto-renal (BOR) syndrome and identifies a novel gene family. *Nat Genet* 1997, **15:**157–164.

- Kumar S, Deffenbacher K, Cremers CW, Van Camp G, Kimberling WJ: Branchio-oto-renal syndrome: identification of novel mutations, molecular characterization, mutation distribution, and prospects for genetic testing. *Genet Test* 1997–1998, 1:243–251.
- Abdelhak S, Kalatzis V, Heilig R, Compain S, Samson D, Vincent C, Levi-Acobas F, Cruaud C, Le MM, Mathieu M, Konig R, Vigneron J, Weissenbach J, Petit C, Weil D: Clustering of mutations responsible for branchio-oto -renal (BOR) syndrome in the eyes absent homologous region (eyaHR) of EYA1. Hum Mol Genet 1997, 6:2247–2255.
- Chang EH, Menezes M, Meyer NC, Cucci RA, Vervoort VS, Schwartz CE, Smith RJ: Branchio-oto-renal syndrome: the mutation spectrum in EYA1 and its phenotypic consequences. *Hum Mutat* 2004, 23:582–589.
- Sanggaard KM, Rendtorff ND, Kjaer KW, Eiberg H, Johnsen T, Gimsing S, Dyrmose J, Nielsen KO, Lage K, Tranebjaerg L: Branchio-otorenal syndrome: detection of EYA1 and SIX1 mutations in five out of six Danish families by combining linkage, MLPA and sequencing analyses. Eur J Hum Genet 2007, 15:1121–1131.
- Orten DJ, Fischer SM, Sorensen JL, Radhakrishna U, Cremers CW, Marres HA, Van Camp G, Welch KO, Smith RJ, Kimberling WJ: Branchio-Oto-Renal Syndrome (BOR): novel mutations in the EYA1 gene, and a review of the mutational genetics of BOR. *Hum Mutat* 2008, 29:537–544.
- Krug P, Morinière V, Marlin S, Koubi V, Gabriel HD, Colin E, Bonneau D, Salomon R, Antignac C, Heidet L: Mutation screening of the EYA1, SIX1, and SIX5 genes in a large cohort of patients harbouring branchio-oto -renal syndrome calls into question the pathogenic role of SIX5 mutations. *Hum Mutat* 2011, 32:183–190.
- 11. Zou D, Silvius D, Rodrigo-Blomqvist S, Enerbäck S, Xu PX: **Eya1 regulates the** growth of otic epithelium and interacts with Pax2 during the development of all sensory areas in the inner ear. *Dev Biol* 2006, **298**:430–441.
- Brugmann SA, Moody SA: Induction and specification of the vertebrate ectodermal placodes: precursors of the cranial sensory organs. *Biol Cell* 2005, 97:303–319.
- 13. Dressler GR: The cellular basis of kidney development. Annu Rev Cell Dev Biol 2006, 22:509–529.
- Li X, Oghi KA, Zhang J, Krones A, Bush KT, Glass CK, Nigam SK, Aggarwal AK, Maas R, Rose DW, Rosenfeld MG: Eya protein phosphatase activity regulates Six1-Dach-Eya transcriptional effects in mammalian organogenesis. *Nature* 2003, 426:247–254.
- Okada M, Fujimaru R, Morimoto N, Satomura K, Kaku Y, Tsuzuki K, Nozu K, Okuyama T, lijima K: EYA1 and SIX1 gene mutations in Japanese patients with branchio-oto-renal (BOR) syndrome and related conditions. *Pediatr Nephrol* 2006, 21:475–481.
- Hoskins BE, Cramer CH, Silvius D, Zou D, Raymond RM, Orten DJ, Kimberling WJ, Smith RJ, Weil D, Petit C, Otto EA, Xu PX, Hildebrandt F: Transcription factor SIX5 is mutated in patients with branchio-oto-renal syndrome. *Am* J Hum Genet 2007, 80:800–804.
- Melnick M, Bixler D, Silk K, Nance WE: Autosomal dominant branchio-oto -renal dysplasia. Birth defects. Birth Defects Orig Artic Ser 1975, 11:121–128.
- Stockley TL, Mendoza-Londono R, Propst EJ, Sodhi S, Dupuis L, Papsin BC: A recurrent EYA1 mutation causing alternative RNA splicing in branchiooto-renal syndrome: implications for molecular diagnostics and disease mechanism. Am J Med Genet A 2009, 149A:322–327.
- Mutsuddi M, Chaffee B, Cassidy J, Silver SJ, Tootle TL, Rebay I: Using Drosophila to decipher how mutations associated with human branchiooto-renal syndrome and optical defects compromise the protein tyrosine phosphatase and transcriptional functions of eyes absent. *Genetics* 2005, **170**:687–695.
- Bellini C, Piaggio G, Massocco D, Perfumo F, Bertini, Gusmano R, Serra G: Branchio-oto-renal syndrome: a report on nine family groups. *Am J Kidney Dis* 2001, 37:505–509.

#### doi:10.1186/1471-2369-14-60

**Cite this article as:** Gigante *et al.*: Branchio-Oto-Renal Syndrome (BOR) associated with focal glomerulosclerosis in a patient with a novel *EYA1* splice site mutation. *BMC Nephrology* 2013 14:60.