## **RESEARCH ARTICLE**

Open Access



# PLA2R antibodies and PLA2R glomerular deposits in psoriasis patients with membranous nephropathy

Yong-Chun Ge<sup>\*†</sup>, Bo Jin<sup>†</sup>, Cai-Hong Zeng, Ming-Chao Zhang, Da-Cheng Chen, Ru Yin and Wei-Bo Le

### Abstract

**Background:** The association between psoriasis and membranous nephropathy (MN) remains largely unclear. We examined the prevalence of serum PLA2R antibody and characterized the expression of PLA2R and THSD7A in glomeruli in patients with MN and psoriasis.

**Methods:** A total of 24 patients with MN without evidence of a secondary cause except psoriasis were enrolled. The clinical and pathological features were retrospectively analyzed. Serum anti-PLA2R antibody was measured using IFA Mosaic. Renal tissue samples stored in the laboratory bio-bank were used for PLA2R staining under immunofluorescence microscopy and THSD7A immunohistochemical analysis.

**Results:** Twenty-four patients (21 male and 3 female) with a mean age of  $43.6 \pm 15.7$  years old were enrolled. Serum anti-PLA2R antibody was positive in 7 patients, which was significantly lower than the positivity observed in idiopathic MN (29.2% vs. 81.7%, *P* < 0.001). Glomerular PLA2R staining was positive in 7 patients with positive serum anti-PLA2R antibody. THSD7A staining was negative in all 24 patients. During the follow-up visits, 13 patients with negative serum PLA2R antibody achieved CR. In contrast, CR was only achieved in 1 patient with positive serum PLA2R antibody, PR was achieved in 2 patients.

**Conclusions:** The prevalence of serum anti-PLA2R antibody and glomerular expression of PLA2R was significantly lower in patients with psoriasis and MN than in those with idiopathic MN, and THSD7A staining was negative, suggesting that MN is associated with psoriasis in the majority of patients. However, idiopathic MN might also accompany psoriasis in a minority of psoriatic patients with positive serum anti-PLA2R antibody.

Keywords: Membranous nephropathy, Psoriasis, PLA2R, Renal biopsy, THSD7A

#### Background

Membranous nephropathy (MN) is a renal disease characterized by subepithelial immune deposits in the glomerulus and is the common cause of nephrotic syndrome in adults. MN has been classified as idiopathic MN and secondary MN associated with other diseases [1]. In 2009, M-type phospholipase A2 receptor (PLA2R) was first reported as a major target antigen for idiopathic MN, and serum autoantibodies to PLA2R can be detected in 70% of patients with idiopathic MN [2]. Thrombospondin type-1 domain-containing 7A (THSD7A) was recently reported as another new target antigen for idiopathic MN, and anti-THSD7A antibodies were positive in the serum of 8-14% patients with idiopathic MN without anti-PLA2R antibodies [3]. Both anti-PLA2R and anti-THSD7A antibodies have been suggested as potential markers for differentiating idiopathic and secondary MN.

Psoriasis is a common chronic inflammatory disorder of the skin, affecting 2% of the population in western countries and 0.47% of the population in China [4–6]. Psoriasis is typically limited to the skin; however, increasing evidence suggests that this condition is associated with systemic disorders, including arthritis, cardiovascular disease, metabolic syndrome, cancer, Crohn's disease, and diabetes mellitus [7, 8].



© The Author(s). 2016 **Open Access** This article is distributed under the terms of the Creative Commons Attribution 4.0 International License (http://creativecommons.org/licenses/by/4.0/), which permits unrestricted use, distribution, and reproduction in any medium, provided you give appropriate credit to the original author(s) and the source, provide a link to the Creative Commons license, and indicate if changes were made. The Creative Commons Public Domain Dedication waiver (http://creativecommons.org/publicdomain/zero/1.0/) applies to the data made available in this article, unless otherwise stated.

<sup>\*</sup> Correspondence: gyc\_626828@126.com

<sup>&</sup>lt;sup>†</sup>Equal contributors

National Clinical Research Center of Kidney Diseases, Jinling Hospital, Nanjing University School of Medicine, Nanjing, Jiangsu 210016, People's Republic of China

An association between kidney disease and psoriasis has also been proposed [9]. A population-based cohort study reported that psoriasis was associated with an increased risk of chronic kidney disease (CKD) independently of traditional risk factors [10]. However, only isolated cases of psoriatic-associated MN have been reported thus far [10–14], and it is not clear whether MN is associated with psoriasis. To our knowledge, there are currently no published studies on the prevalence of serum PLA2R antibodies and the glomerular expression of PLA2R and THSD7A in patients with psoriasis and MN.

In the present study, we evaluated 24 cases of renal biopsy-confirmed MN in patients with psoriasis to examine the prevalence of serum PLA2R antibodies and characterize the glomerular expression of PLA2R and THSD7A.

#### Methods

#### **Study patients**

In this retrospective study, we reviewed the records of patients who underwent native renal biopsy between 2003 and 2013 at the National Clinical Research Center of Kidney Diseases, Jinling Hospital, Nanjing University School of Medicine. A total of 33 patients showed biopsy-confirmed MN and psoriasis. Among these individuals, 5 patients with positive anti-nuclear autoantibodies (ANA) and 4 patients with hepatitis B virus (HBV) infection were excluded. A total of 24 patients with MN without evidence of a secondary cause, except psoriasis, were enrolled in the present study. This study was approved through the Ethics Committee of Jinling Hospital, Nanjing University School of Medicine.

#### **Diagnosis of psoriasis**

We reviewed the records of the psoriatic patients to confirm that typical skin lesions of psoriasis had been described, including red macules and papules with adherent silvery scales, the thin film phenomenon, and the dot hemorrhage phenomenon. At least one dermatologist at Jinling Hospital made diagnosed the psoriasis. Psoriasis Area Severity Index (PASI) scores were not available.

#### **Clinical characteristics**

Gender, age, duration of psoriasis and kidney disease, body mass index (BMI), hypertension, and diabetes mellitus were recorded. A BMI  $\geq$ 25 kg/m<sup>2</sup> but <28 kg/m<sup>2</sup> was defined as overweight, and a BMI  $\geq$ 28 kg/m<sup>2</sup> was defined as obesity.

Urine protein excretion for 24 hours, urinary sediment red blood cell counts, urinary N-acetyl- $\beta$ -D glucosaminidase (NAG) enzyme, and urinary retinol-binding protein (RBP) were recorded. The following blood parameters were also recorded, including serum creatinine; albumin; cholesterol; triglycerides; hemoglobin (Hb; anemia was defined as Hb <12 g/dl in men and <11 g/dl in women); serum C3, C4, and rheumatoid factor (RF); serum ANA, anti-double-stranded DNA antibody (A-dsDNA); serum HBV markers; anti-HCV antibodies; anti-PLA2R antibody, measured using IFA Mosaic (EUROIMMUN AG, Lübeck, Germany); and the CKD Epidemiology Collaboration (CKD-EPI) creatinine equation was used to estimate the glomerular filtration rate (eGFR) [15]. The serum anti-PLA2R antibody was tested using the serum collected at the time of renal biopsy.

#### Pathological characteristics

A percutaneous renal biopsy was performed. All cases were processed using light, immunofluorescence and electron microscopy. The renal biopsy procedure was specified as follows: the samples were sectioned at 1.5  $\mu$ m after embedded in paraffin, followed by hematoxylin-eosin, periodic acid-Schiff, periodic acid-silver methenamine (PASM),and Masson staining. More than 10 glomeruli were observed under light scope in each renal tissue sample. The samples were sectioned under frozen conditions and cut at 4  $\mu$ m for immunofluorescence staining, followed by staining for IgG, IgA, IgM, C3, C1q,  $\kappa$  and  $\lambda$ -light chain using polyclonal FITC-conjugated antibodies. The deposits, staining intensity, and distribution were observed. The electron microscopy observations were performed using a Hitachi 7500 electron microscope.

The indirect immunofluorescence assay of deposits of IgG subclasses was performed as previously reported [16]. The slides prepared under frozen conditions were dried, sealed with 10% fetal serum, followed by rinsing with PBS for 5 minutes. The primary mouse anti-human IgG1, IgG2, IgG3 and IgG4 monoclonal antibodies (clone 8c/6-39, HP-6014, HP-6050 and HP-6025, Sigma-Aldrich) were diluted 1:400 and added, followed by culturing for 2 hours. FITC-labeled rabbit anti-mouse IgG secondary antibody (1:50; DAKO) was added after rinsing the slides with PBS for 5 minutes, and then cultured for 30 minutes. The slides were dried and sealed with glycerin, and observed under a fluorescence microscope. The immunofluorescence intensity of the IgG subclasses was graded as negative, 1+, or 2 + .

PLA2R staining was performed for all patients using the renal tissue samples stored in our bio-bank. The biopsies were stained for subsequent immunofluorescence analysis of the pronase-digested paraffin sections using rabbit anti-PLA2R as the primary antibody (Sigma-Aldrich) and polyclonal goat anti-rabbit IgG (Life Technologies) as the secondary antibody. Glomerular THSD7A expression was observed through immunohistochemical analysis according to the methods of Tomas et al. [3]

#### Outcomes

Remission of MN was defined according to 2012 KDIGO guidelines [17]. A complete remission (CR) was defined as a urine protein <0.5g/24h, a partial remission (PR) was defined as a urine protein of 0.5-3.5g/24h with  $\geq$ 50% reduction compared with baseline. Patients who did not meet the definitions of CR or PR were assigned to no response (NR).

#### Statistical analysis

Continuous variables are expressed as the means ± the standard error or median. Differences between the groups were analyzed using Student's t-test. The qualitative data were analyzed using the chi-square ( $\chi$ 2) or Fisher's exact test, as indicated and expressed as percentages. The reported p-values were two-sided, and a *p*-value < 0.05 was considered statistically significant. All the analyses were performed using SPSS software (version 18.0, SPSS Inc., USA).

#### Results

#### General clinical information

The present study enrolled 24 patients (21 male and 3 female) with a mean age of  $43.6 \pm 15.7$  years old (ranging from 17 to 69), a median duration of psoriasis of 72 (4-480) months, and a median duration of kidney disease of 2 (0.3-108) months. All 24 patients presented with psoriasis vulgaris. Psoriasis vulgaris occurred before the onset of kidney disease in 23 patients. Psoriasis vulgaris and MN were diagnosed at the same time in only 1 patient. Interestingly, among the 18 patients with a detailed BMI record, 6 patients were obese and 4 patients were diagnosed with diabetes mellitus, 9 patients were diagnosed with anemia. The general characteristics of the patients at renal biopsy are listed in Table 1.

All patients were negative for ANA, A-dsDNA and RF. C3 was decreased in 4 patients, and C4 was normal in all patients. The urinary markers of renal tubular injury were also observed. NAG enzyme was increased in 20 patients, and RBP was increased in 14 patients.

#### Pathologic manifestation

The pathological characteristics of the patients are shown in Fig. 1. Stiff glomerular peripheral capillary loops, subepithelial fuchsinophilic deposits, and thickening of glomerular basement membrane were observed under light microscopy. Atypical MN with mesangial proliferation was observed in 23 patients (mild proliferation in 20 patients and moderate in 3 patients). A total of 16 patients showed a few infiltrating cells in glomeruli, including monocytes and/or neutrophil granulocytes, and 15 patients had mild tubulointerstitial fibrosis, 13 patients had acute tubular injury, and 18 patients had focal concentrations of infiltrated monocytes, neutrophil granulocytes and plasma cells. Hyaline degeneration of the interstitial small artery was observed in 12 patients (9 patients with hypertension and 3 patients without).

The findings from immunofluorescence and electron microscopy analyses are listed in Table 2. Granular deposits of IgG and C3 along the capillary loop of the glomeruli were observed in all the patients. Codeposits of C1q were positive in 11 patients. Positivity for IgG, IgA, IgM, C3, and C1q were present in 4 patients. The immunofluorescence staining of IgG subclasses was also performed. Deposits of IgG1, IgG2, IgG3 and IgG4 were observed in 4 patients, deposits of IgG1, IgG2 and IgG4 were observed in 13 patients, and deposits of IgG1 and IgG4 were observed in 6 patients. In the 7 patients with PLA2R positive MN, 5 patients had IgG4 predominant staining in biopsy, 1 patient had equal fluorescence intensity of IgG1 and IgG4 staining, and 1 patient had no glomeruli under immunofluorescence staining.

The detailed characteristics were recorded under electron microscopy in 20 patients, showing that 4 patients were classified as stage I MN, 8 patients were classified as stage II MN and 8 patients were classified as stage III MN. In addition to subepithelial electron-dense deposits, electron-dense deposits in the mesangium were observed in 9 patients. The effacement of foot processes in podocytes was observed in all patients.

## Serum anti-PLA2R antibody and glomerular expression of PLA2R and THSD7A

Serum anti-PLA2R antibody was positive in only 7 of the 24 patients, a result significantly lower than that observed in idiopathic MN in a previous report (29.2% vs. 81.7%, P < 0.001) [18].

The glomerular expression of PLA2R and THSD7A was observed through immunofluorescence staining and immunohistochemical analysis, respectively (Fig. 2). PLA2R was positive in the glomeruli of 7 patients whose serum PLA2R antibody was positive, which is significantly lower than that in patients with idiopathic MN, as reported previously [19] (29.2% vs 69.3%, P = 0.001). THSD7A was negative in all 24 patients.

We compared the clinical characteristics between patients with serum PLA2R antibody and patients without PLA2R antibody. There was no significant difference in proteinuria, serum albumin, serum creatinine, and eGFR.

#### Treatment and prognosis

The treatments for psoriasis prior to renal biopsy included oral steroids in 3 patients, and oral Tripterygium wilfordii Hook F (TwHF) in 2 patients. The remainder of the patients had used topical treatments, such as corticosteroids, vitamin D analogs, and sulfur ointments; no

Case	Gender	Duration of psoriasis(m)	Duration of kidney disease(m)	Upro (g/24 h)	RBC (×10 <sup>4</sup> /ml)	Serum Alb (g/L)	SCr (mg/dl)	eGFR (ml/min/1.73 m <sup>2</sup> )	Anti-PLA2R antibody	Treatment	Outcome
1	М	36	36	3.95	1	29.7	0.64	143.95	-	Pred + TwHF	CR
2	М	60	4	7.71	1	29.9	0.87	107.95	-	TwHF	CR
3	Μ	12	2	2.9	1	37.9	0.85	122.82	-	TwHF	CR
4	F	96	48	1.11	1	39.3	0.73	118.94	-	FK506	CR
5	Μ	24	2.33	5.97	35	21	0.61	138.79	-	TwHF,CsA	CR
6	Μ	36	12	0.74	1	45.9	0.9	109.49	-	TwHF	CR
7	F	84	2	5.44	1	21.2	0.52	126.83	-	NA	LOST
8	М	60	2	4.78	1	21.9	1.31	55.16	-	NA	LOST
9	F	120	3	0.59	1	38.7	0.48	128.39	-	Pred + TwHF	CR
10	М	12	2	9.3	1	25.9	0.73	114.41	-	TwHF	CR
11	М	180	6	7.43	1	24.6	1.31	64.38	-	Pred + TwHF	CR
12	М	4	1.33	4.91	34	23.5	0.71	100.55	+	TwHF	ESRD
13	М	12	1	4.24	1	24.1	1.09	89.33	+	Pred + TwHF	PR
14	М	120	0.33	4.96	1	21.7	0.81	112.74	-	Pred + TwHF	CR
15	М	240	108	8.29	1	25.4	1.01	81.04	+	TwHF	PR
16	М	24	2	2.5	1	37.9	0.68	110.58	-	TwHF	CR
17	М	216	2	0.63	1	44.9	0.85	108.23	-	TwHF	CR
18	М	360	1	1.09	27	37.7	0.91	89.38	+	TwHF	CR
19	М	48	3	5.23	1	30.7	0.8	122.43	+	Pred + TwHF	NR
20	М	120	15	9.42	1	17.8	2.18	31.97	+	Pred + TwHF	NR
21	Μ	60	0.3	8.42	74	19.2	1.55	51.43	+	NA	LOST
22	Μ	240	0.25	5.47	8	20.5	1.12	76.18	-	FK506 + Pred	CR
23	М	480	1	8.67	10	19.8	1.02	75.7	-	NA	LOST
24	Μ	480	4	6.02	1	18.8	2.09	32.94	-	NA	LOST

Table 1 Clinical findings at biopsy and follow-up visits in patients with psoriasis and membranous nephropathy

NSAIDs, cyclosporin A, methotrexate,D-penicilliamine, or gold salts were used in these patients.

Treatment and prognosis information for MN was available for 19 patients, and 5 patients were lost during the follow-up visits (Table 1). A total of 10 patients were treated with TwHF, while 7 patients were treated with TwHF plus prednisone (Pred) at 30 mg per day, and 2 patients were treated with tacrolimus.

CR was achieved in 14 (73.7%) patients (8 patients were treated with TwHF, 4 patients were treated with TwHF plus Pred, and 2 patients were treated with tacrolimus). PR was achieved in 2 (10.5%) patients (1 patient was treated with TwHF and 1 patient was treated with TwHF plus Pred). NR was observed in 3 (15.8%) patients who received TwHF plus Pred, including 1 patient who progressed to end stage renal disease after 12 months treatment with TwHF.

Interestingly, we also observed that in the 17 patients with negative serum PLA2R antibody, 13 patients achieved CR and 4 patients were lost. In contrast, in the 7 patients with positive serum PLA2R antibody, CR was achieved in only 1 patient, PR was achieved in 2 patients,

NR was in 3 patients, and 1 patient was lost during the follow-up visits. Unfortunately, the prognosis of psoriasis was not quantitative evaluated because PASI scores were not available at baseline and follow-up visits. However, we indeed observed the significant improvements in skin lesions in patients 2, 10, 11, 16, who achieved CR in proteinuria after the TwHF or Pred + TwHF treatment. The detailed outcomes of psoriasis in other patients were not available during follow-up visits.

#### Discussion

MN is classified as either idiopathic or secondary to various underlying diseases, such as autoimmune diseases, viral hepatitis, malignancies, or exposure to toxins or drugs. The M-type PLA2R and THSD7A have been identified as major target podocyte antigens involved in adults with idiopathic MN, and serum anti-PLA2R antibodies have a high sensitivity and specificity for idiopathic MN [2, 3, 18, 20–22]. Although MN associated with psoriasis has also been documented in case reports, describing improvements in both MN and skin lesions in psoriatic patients and the complete remission of

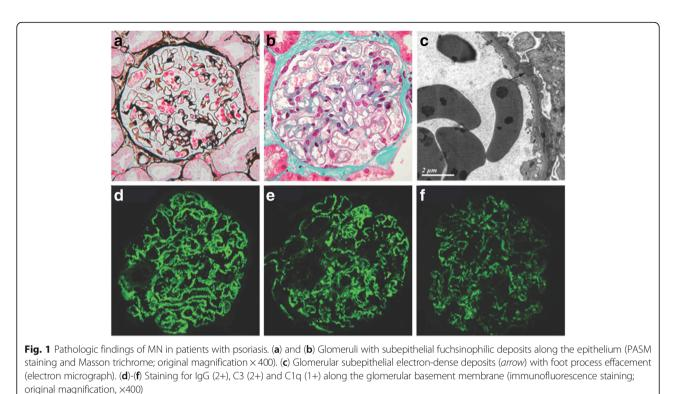

proteinuria and skin symptoms after the successful treatment of psoriasis, there have been no studies concerning the glomerular expression of PLA2R and THSD7A in patients with psoriasis and MN. Thus, the association of psoriasis and MN remains uncertain.

The present study was the first to examine the prevalence of serum PLA2R antibodies and characterize the glomerular expression of PLA2R and THSD7A in patients with psoriasis and MN. The findings showed only 7 patients with positive serum anti-PLA2R antibody and glomerular PLA2R expression, which was significantly lower than that observed in patients with idiopathic MN [18]. The anti-PLA2R antibody was measured using IFA Mosaic in the present study, while it was measured using western blot in the previous study. Although different assays may have different sensitivity and specificity, a series of studies have confirmed the concordant results of anti-PLA2R antibody with IFA Mosaic and western blot methods [23–25]. In addition, we also perform the PLA2R staining of the renal tissue. Hence, the results of our present study were reliable and comparable to the results of our previous reported study. These findings also indicated that the MN was secondary in a majority of patients with psoriasis. However, the coincidental occurrence of idiopathic MN with psoriasis should be considered in the patients with serum anti-PLA2R antibody.

Although psoriasis is a common chronic inflammatory disorder of the skin, increasing evidence has demonstrated that psoriasis is associated with an increased risk of CKD and urinary albumin excretion [26, 27]. A population-based cohort study demonstrated that moderate to severe psoriasis was associated with an increased risk of CKD, independent of traditional risk factors [10]. In another cross sectional study, Yang et al reported that renal failure was more prevalent in patients with severe psoriasis than in age- and sex-matched controls [28]. In addition, multiple cross-sectional studies had also observed a greater prevalence of microalbuminuria [26]. Psoriatic nephropathy is recently described. Nephropathy associated with psoriasis has been increasingly reported in recent years. These kidney diseases include IgA nephropathy [29, 30], MN [11–14], membranoproliferative glomerulonephritis [31], focal segmental glomerulosclerosis [32], minimal change disease [33], AAamyloidosis [34], and therapy-related tubular-interstitial alteration [26].

In the present study, 24 psoriatic patients were diagnosed with MN according to renal pathological findings and had long-standing psoriasis prior to the appearance of proteinuria. These patients were never administered nephrotoxic drugs (such as NSAIDs, gold salts, or D-penicillamine) or experienced systemic lupus erythematosus (SLE),malignancies,or HBV or HCV infection. However, immunofluorescence assays showed that 11 of the 24 patients had granular parietal C1q deposits associated with IgG in the glomeruli, and 4 of these 11 patients had codeposits of IgA and IgM. C1q is typically absent or observed at low levels in idiopathic MN,

Case	IF findings							Electron microscopy findings				
	lgG	lgA	lgM	C3	C1q	PLA2R	lgG subtyping	Subepithelial deposits	Subendothelial deposits	Mesangial deposits	Stage of MN	
1	1+	1+	1+	1+	1+	Neg	lgG1 1+ , lgG2 1+, lgG4 2+	ND	ND	ND	ND	
2	2+	1+	Neg	2+	Neg	Neg	lgG1 2+ , lgG2 1+, lgG4 1+	ND	ND	ND	ND	
3	1+	Neg	1+	1+	1+	Neg	lgG1 2+, lgG4 2+	ND	ND	ND	ND	
4	2+	1+	1+	2+	Neg	Neg	lgG1 2+, lgG4 2+	ND	ND	ND	ND	
5	2+	1+	Neg	2+	Neg	Neg	lgG1 2+ , lgG2 1+, lgG4 2+	+	Neg	Neg	2	
6	4+	1+	1+	2+	1+	Neg	lgG1 2+, lgG4 1+	+	Neg	Neg	2	
7	2+	Neg	Neg	1+	Neg	Neg	lgG1 2+ , lgG2 1+, lgG4 2+	+	+	+	2	
8	2+	Neg	Neg	2+	1+	Neg	lgG1 2+ , lgG2 1+, lgG4 1+	+	Neg	Neg	2	
9	2+	1+	Neg	1+	Neg	Neg	lgG1 2+, lgG4 2+	+	Neg	+	3	
10	2+	Neg	Neg	2+	1+	Neg	lgG1 2+ , lgG2 1+, lgG4 2+	+	Neg	+	1	
11	2+	Neg	Neg	2+	1+	Neg	lgG1 2+ , lgG2 1+, lgG4 1+	+	+	+	1	
12	2+	1+	1+	2+	1+	+	lgG1 1+ , lgG2 1+, lgG4 2+	+	Neg	Neg	3	
13	2+	Neg	Neg	1+	1+	+	lgG1 1+, lgG2 1+, lgG3 1+, lgG4 2+	+	Neg	+	3	
14	2+	Neg	Neg	2+	Neg	Neg	lgG1 2+, lgG4 1+	+	Neg	Neg	1	
15	2+	Neg	Neg	1+	Neg	+	No glomeruli	+	Neg	Neg	3	
16	2+	Neg	Neg	Neg	Neg	Neg	lgG1 1+ , lgG2 1+, lgG4 2+	+	Neg	+	2	
17	2+	1+	1+	1+	1+	Neg	lgG1 2+ , lgG2 1+, lgG4 1+	+	Neg	+	3	
18	2+	Neg	Neg	2+	1+	+	lgG1 1+ , lgG2 1+, lgG4 2+	+	Neg	Neg	2	
19	2+	2+	Neg	1+	Neg	+	lgG1 2+ , lgG2 1+, lgG4 2+	+	Neg	+	3	
20	2+	Neg	Neg	2+	1+	+	lgG1 2+, lgG2 1+, lgG3 1+, lgG4 3+	+	Neg	Neg	2	
21	2+	Neg	Neg	2+	Neg	+	lgG1 1+, lgG2 1+, lgG3 2+, lgG4 2+	+	+	+	3	
22	2+	Neg	1+	2+	Neg	Neg	lgG1 2+, lgG4 2+	+	Neg	Neg	2	
23	2+	Neg	Neg	2+	Neg	Neg	lgG1 3+, lgG2 2+, lgG3 1+, lgG4 2+	+	Neg	Neg	1	
24	2+	Neg	Neg	2+	Neg	Neg	lgG1 2+ , lgG2 1+, lgG4 2+	+	Neg	Neg	3	

Table 2 IF and EM findings in patients with psoriasis and membranous nephropathy

whereas it is typically more present in secondary disease [35]. Thus, it is reasonable to speculate that the pathogenesis of MN in psoriatic patients differs from the pathogenesis of idiopathic MN.

Additionally, immunofluorescence staining showed that variations in the distribution of IgG subclasses reflect predominant Th1 and Th2 immune responses [36]. Larsen et al had found that secondary membranous nephropathy with positive PLA2R1 showed IgG4predominant staining, the IgG4 predominance raises the possibility that these cases are more pathogenically related to primary membranous nephropathy than secondary [37]. In this study, glomerular deposits of both IgG1 and IgG4 were observed in all patients, indicating that both Th1 and Th2 immune response participated in the pathogenesis of MN associated with psoriasis. The immunofluorescence intensity of IgG1 was stronger than that of IgG4 in 7 of 17 patients with negative serum PLA2R antibody, in contrast the intensity of IgG4 was stronger than that of IgG1 in 5 of 7 patients with positive serum PLA2R antibody. The distribution of glomerular IgG subclasses further indicated that MN was secondary in cases of psoriasis with negative serum PLA2R antibody, and idiopathic MN might also be coincident with the occurrence of psoriasis in patients with positive serum PLA2R antibody.

The optimal therapeutic management of secondary MN involves treating the underlying clinical conditions and diseases implicated in the etiology of MN. In the present study, the response to treatment with Pred and (or) TwHF was better in patients with negative PLA2R antibody than in those with positive PLA2R antibody. Previous studies have also demonstrated that proteinuria was decreased after the successful treatment of psoriasis. The relatively well response to treatment with corticosteroids and TwHF also indicated that MN was associated with psoriasis in patients with negative PLA2R antibody.

The mechanism underlying the association between MN and psoriasis remains unclear. Some authors have suggested that the immunological mechanism responsible for the association between SLE and secondary MN

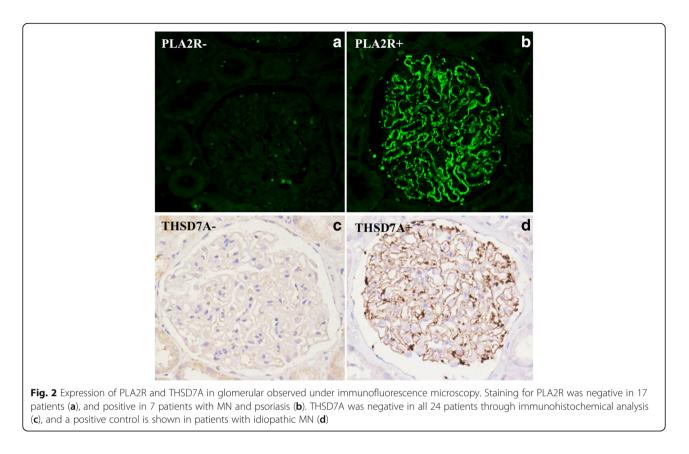

could also be involved in psoriasis [12, 14]. Susceptibility loci shared between patients with psoriasis and SLE in a Chinese population has been identified [38]. In addition, the circulation antigen or immune complexes associated with psoriasis could also deposit in the subepithelial space as another potential mechanism for MN associated with psoriasis. Unfortunately, no antigen associated with psoriasis and MN has been identified because of the relatively rare cases. In the present study, although 5 patients with positive ANA were excluded, low C3 levels were observed in 4 patients, implying that an autoimmune mechanism might play an important role in the association between MN and psoriasis.

Psoriasis vulgaris was observed in all the 24 patients,which is the most common psoriasis type in China [5]. Increasing evidence suggests that psoriasis is associated with diabetes, metabolic syndrome, and cardiovascular disease, independent of traditional risk factors [39–41]. The results of the present study also indicated that a high prevalence of obesity, diabetes mellitus and hypertension as additional risk factors, consistent with the findings of a previous study.

Due to its retrospective nature, this study has several limitations. First, the severity of psoriasis was not recorded; therefore, potential associations between the severity and renal manifestations of psoriasis could not be analyzed. Second, the treatments and outcomes of skin lesions were not quantitative analyzed during the follow-up visits. Although these limitations exist, the findings of the present study suggest that dermatologists and nephrologists should be aware of the association between MN and psoriasis.

#### Conclusions

In summary, we observed the prevalence of serum PLA2R antibodies and glomerular expression of PLA2R and THSD7A in patients with psoriasis and MN. The lower proportion of positive serum PLA2R antibody and glomerular expression of PLA2R, negative expression of THSD7A, pathological manifestation and distribution of IgG subclasses indicated that MN was associated with psoriasis in a majority of patients. However, idiopathic MN might also be coincident with the occurrence of psoriasis in patients with positive serum PLA2R antibody. Thus, it is important for dermatologists and nephrologists to be aware of the association between membranous nephropathy and psoriasis. Further studies are needed to determine the pathogenesis, optimal treatment, and outcomes of membranous nephropathy associated with psoriasis.

#### Abbreviations

A-dsDNA: Anti-double-stranded DNA antibody; ANA: Anti-nuclear autoantibodies; BMI: Body mass index; CKD: Chronic kidney disease; CR: Complete remission; eGFR: estimate glomerular filtration rate; HBV: Hepatitis B virus; MN: Membranous nephropathy; NAG: N-acetyl-β-D glucosaminidase; NR: No remission; PASI: Psoriasis Area Severity Index; PASM: Periodic acid-silver methenamine; PLA2R: M-type phospholipase A2 receptor; PR: Partial remission; Pred: Prednisone; RBP: Retinol-binding protein; RF: Rheumatoid factor; THSD7A: Thrombospondin type-1 domain-containing 7A; TwHF: Tripterygium wilfordii Hook F

#### Acknowledgements

The authors are grateful to all physicians and technicians in National Clinical Research Center of Kidney Diseases, Jinling Hospital who contributed data on which this article is based. We also offer our sincere thanks to all the participants.

#### Funding

This work was financially supported, in part, through grants from the National Key Technology R&D Program (No. 2013BAI09B04 and No. 2015BAI12B05) and the National Basic Research Program of China 973 (Program No. 2012CB517600 and No. 2012CB517606) and the Clinical Research Program of Jiangsu Province (No. BL2012007).

#### Availability of data and material

All the data supporting our findings is contained within the manuscript.

#### Authors' contributions

GYC and JB designed the study. JB, GYC and LWB collected samples and clinical information. ZCH, ZMC, CDC and YR performed the laboratory assays. GYC and JB performed the statistical analyses and wrote the manuscript. The final version of the manuscript was approved by all authors.

#### **Competing interests**

The authors declare that they have no competing interests.

#### Consent for publication

Not applicable.

#### Ethics approval and consent to participate

This study was approved through the local ethics committee of Jinling Hospital. The study has been performed in accordance with the ethical standards laid down in the 1964 Declaration of Helsinki. All the enrolled patients have signed the consents of renal biopsy and researches before renal biopsy was performed.

#### **Disclosure summary**

The authors have no competing interests to declare. All authors have approved the final version of the manuscript and agreed to submit it for publication.

#### Received: 11 August 2016 Accepted: 15 November 2016 Published online: 22 November 2016

#### References

- Zeng CH, Chen HM, Wang RS, Chen Y, Zhang SH, Liu L, Li LS, Liu ZH. Etiology and clinical characteristics of membranous nephropathy in Chinese patients. Am J Kidney Dis. 2008;52:691–8.
- Beck Jr LH, Bonegio RG, Lambeau G, Beck DM, Powell DW, Cummins TD, Klein JB, Salant DJ. M-type phospholipase A2 receptor as target antigen in idiopathic membranous nephropathy. N Engl J Med. 2009;361(1):11–21.
- Tomas NM, Beck Jr LH, Meyer-Schwesinger C, Seitz-Polski B, Ma H, Zahner G, Dolla G, Hoxha E, Helmchen U, Dabert-Gay AS, Debayle D, Merchant M, Klein J, Salant DJ, Stahl RA, Lambeau G. Thrombospondintype-1domain-containing 7A in idiopathic membranous nephropathy. N Engl J Med. 2014;371:2277–87.
- Gelfand JM, Weinstein R, Porter SB, Neimann AL, Berlin JA, Margolis DJ. Prevalence and treatment of psoriasis in the United Kingdom: a populationbased study. Arch Dermatol. 2005;141(12):1537–41.
- Ding X, Wang T, Shen Y, Wang X, Zhou C, Tian S, Liu Y, Peng G, Zhou J, Xue S, Wang R, Tang Y, Meng X, Pei G, Bai Y, Liu Q, Li H, Zhang J. Prevalence of psoriasis in China: a population-based study in six cities. Eur J Dermatol. 2012;22(5):663–7.
- Raychaudhuri SK, Maverakis E, Raychaudhuri SP. Diagnosis and classification of psoriasis. Autoimmun Rev. 2014;13(4-5):490–5.

- American Academy of Dermatology Work Group, Menter A, Korman NJ, Elmets CA, Feldman SR, Gelfand JM, Gordon KB, Gottlieb A, Koo JY, Lebwohl M, Leonardi CL, Lim HW, Van Voorhees AS, Beutner KR, Ryan C, Bhushan R. Guidelines of care for the management of psoriasis and psoriatic arthritis: section 6. Guidelines of care for the treatment of psoriasis and psoriatic arthritis: case-based presentations and evidence-based conclusions. J Am Acad Dermatol. 2011;65(1):137–74.
- Gottlieb AB, Dann F. Comorbidities in patients with psoriasis. Am J Med. 2009;122(12):1150. e1-9.
- Singh NP, Prakash A, Kubba S, Ganguli A, Singh AK, Sikdar S, Agarwal SK, Dinda AK, Grover C. Psoriatic nephropathy–does an entity exist? Ren Fail. 2005;27(1):123–7.
- Wan J, Wang S, Haynes K, Denburg MR, Shin DB, Gelfand JM. Risk of moderate to advanced kidney disease in patients with psoriasis: population based cohort study. BMJ. 2013;347:f5961.
- Tani Y, Yamamoto T, Shimazaki K, Kawai K, Nishide K, Abe T. A case of psoriasis vulgaris associated with nephrotic syndrome histologically overlapping of membranous nephropathy and IgA nephropathy. Nihon Naika Gakkai zasshi. 1988;77(7):1081–4.
- Sakemi T, Hayashida R, Ikeda Y, Baba N, Nishihara G, Kohda H. Membranous glomerulonephropathy associated with psoriasis vulgaris. Nephron. 1996;72(2):351–2.
- Yamaji H, Shikata K, Wada J, Hayashi Y, Ikeda S, Makino H. A case of membranous nephropathy associated with psoriasis vulgaris. Nephron. 1998;80(1):111–2.
- Florit EA, Ubeda-Aranda I, Delgado-Conde P, Rodríguez-Cubillo B, Monzón-Vázquez T, de la Flor Merino JC, Valga-Amado F, Barrientos-Guzmán A. Membranous glomerulonephritis, psoriasis and etanercept. A chance or causal association? Nefrologia. 2012;32(2):228–32.
- Levey AS, Stevens LA. Estimating GFR using the CKD Epidemiology Collaboration (CKD-EPI) creatinine equation: more accurate GFR estimates, lower CKD prevalence estimates, and better risk predictions. Am J Kidney Dis. 2010;55:622–7.
- Li SJ, Zhang SH, Chen HP, Zeng CH, Zheng CX, Li LS, Liu ZH. Mercuryinduced membranous nephropathy: clinical and pathological features. Clin J Am Soc Nephrol. 2010;5:439–44.
- Cattran DC, Feehally J, Cook HT, Liu ZH, Fervenza FC, Mezzano SA, Floege J, Nachman PH, Gipson DS, Praga M, Glassock RJ, Radhakrishnan J,Hodson EM, Rovin BH, Jha V, Troyanov S, Li PK, Wetzels JF. Kidney Disease: Improving Global Outcomes (KDIGO) Glomerulonephritis Work Group: KDIGO clinical practice guideline for glomerulonephritis. Kidney Int Suppl. 2012;2:186–97.
- Qin W, Beck Jr LH, Zeng C, Chen Z, Li S, Zuo K, Salant DJ, Liu Z. Antiphospholipase A2 receptor antibody in membranous nephropathy. J Am Soc Nephrol. 2011;22(6):1137–43.
- Hoxha E, Kneißler U, Stege G, Zahner G, Thiele I, Panzer U, Harendza S, Helmchen UM, Stahl RA. Enhanced expression of the M-type phospholipase A2 receptor in glomeruli correlates with serum receptor antibodies in primary membranous nephropathy. Kidney Int. 2012;82(7):797–804.
- Hoxha E, Harendza S, Zahner G, Panzer U, Steinmetz O, Fechner K, Helmchen U, Stahl RA. An immunofluorescence test for phospholipase-A(2)-receptor antibodies and its clinical usefulness in patients with membranous glomerulonephritis. Nephrol Dial Transplant. 2011;26(8):2526–32.
- Knehtl M, Debiec H, Kamgang P, Callard P, Cadranel J, Ronco P, Boffa JJ. A case of phospholipase A(2) receptor-positive membranous nephropathy preceding sarcoid-associated granulomatous tubulointerstitial nephritis. Am J Kidney Dis. 2011;57(1):140–3.
- 22. Ronco P, Debiec H. Pathogenesis of membranous nephropathy: recent advances and future challenges. Nat Rev Nephrol. 2012;8(4):203–13.
- 23. Debiec H, Ronco P. PLA2R autoantibodies and PLA2R glomerular deposits in membranous nephropathy. N Engl J Med. 2011;364:689–90.
- Hihara K, Iyoda M, Tachibana S, Iseri K, Saito T, Yamamoto Y, Suzuki T, Wada Y, Matsumoto K, Shibata T. Anti-Phospholipase A2 Receptor (PLA2R) Antibody and Glomerular PLA2R Expression in Japanese Patients with Membranous Nephropathy. PLoS One. 2016;11(6), e0158154.
- Timmermans SA, Damoiseaux JG, Heerings-Rewinkel PT, Ayalon R, Beck Jr LH, Schlumberger W, Salant DJ, van Paassen P. Evaluation of anti-PLA2R1 as measured by a novel ELISA in patients with idiopathic membranous nephropathy: a cohort study. Am J Clin Pathol. 2014;142(1):29–34.
- Dervisoglu E, Akturk AS, Yildiz K, Kiran R, Yilmaz A. The spectrum of renal abnormalitiesin patients with psoriasis. Int Urol Nephrol. 2012;44:509–14.
- Szepietowski JC, Bielicka E, Wasik F, Kopec W, Szepietowski T. Microalbuminuria as asubclinical marker of renal impairment in subjects with psoriasis vulgaris. J Eur Acad Dermatol Venereol. 2000;14:513–4.

- Yang YW, Keller JJ, Lin HC. Medical comorbidity associated with psoriasis in adults: apopulation-based study. Br J Dermatol. 2011;165:1037–43.
- Jiao Y, Xu H, Li H, Li X. Mesangial proliferative glomerulonephritis with or without IgA deposits: the morphological characters in psoriasis vulgaris. Nephron Clin Pract. 2008;108(3):c221–5.
- Nakamura-Wakatsuki T, Kato Y, Sakurai K, Yamamoto T. A case of severe erythrodermic psoriasis associated with IgA nephropathy. Int J Dermatol. 2013;52(12):1579–81.
- Akoglu H, Dede F, Akoglu G, Gonul II, Odabas AR. Membranoproliferative glomerulonephritis associated with psoriasis vulgaris. Ren Fail. 2009;31(9):858–61.
- Ceri M, Kurultak I, Unverdi S, Altay M, Duranay M. An unusual cause of focal segmental glomerulosclerosis: psoriasis vulgaris. Ren Fail. 2010;32(5):639–41.
- Bagga A, Menon S, Hari P, Mantan M, Dinda A. Nephrotic syndrome preceding psoriasis in children. Pediatr Nephrol. 2007;22(9):1373–6.
- Tsuda S, Maeyama Y, Yamamoto N, Sasai Y, Yoshida K. Secondary amyloidosis complicating arthropathic psoriasis. Clin Exp Dermatol. 1996;21(2):141–4.
- Ma H, Sandor DG, Beck Jr LH. The role of complement in membranous nephropathy. Semin Nephrol. 2013;33(6):531–42.
- Holdsworth SR, Kitching R, Tipping PG. Th1 and Th2 helper cell subsets affect patterns of injury and outcomes inglomerulonephritis. Kidney Int. 1999;55:1198–216.
- Larsen CP, Messias NC, Silva FG, Messias E, Walker PD. Determination of primary versus secondary membranous glomerulopathy utilizing phospholipase A2 receptor staining in renal biopsies. Mod Pathol. 2013;26(5):709–15.
- Li Y, Cheng H, Zuo XB, Sheng YJ, Zhou FS, Tang XF, Tang HY, Gao JP, Zhang Z, He SM, Lv YM, Zhu KJ, Hu DY, Liang B, Zhu J, Zheng XD, Sun LD, Yang S, Cui Y, Liu JJ, Zhang XJ. Association analyses identifying two common susceptibility loci shared by psoriasis and systemic lupus erythematosus in the Chinese Han population. J Med Genet. 2013;50(12):812–8.
- Gelfand JM, Neimann AL, Shin DB, Wang X, Margolis DJ, Troxel AB. Risk of myocardial infarction in patients with psoriasis. JAMA. 2006;296:1735–41.
- Azfar RS, Seminara NM, Shin DB, Troxel AB, Margolis DJ, Gelfand JM. Increased risk of diabetes mellitus and likelihood of receiving diabetes mellitus treatment in patients with psoriasis. Arch Dermatol. 2012;148:995–1000.
- 41. Griffiths CE, Barker JN. Pathogenesis and clinical features of psoriasis. Lancet. 2007;370:263–71.

# Submit your next manuscript to BioMed Central and we will help you at every step:

- We accept pre-submission inquiries
- Our selector tool helps you to find the most relevant journal
- We provide round the clock customer support
- Convenient online submission
- Thorough peer review
- Inclusion in PubMed and all major indexing services
- Maximum visibility for your research

