## **CASE REPORT**

## **BMC** Nephrology

## **Open Access**

# Muir–Torre syndrome: sebaceous carcinoma concurrent with colon cancer in a kidney transplant recipient; a case report



Masahiro Tomonari<sup>1†</sup>, Mariko Shimada<sup>2†</sup>, Yasuyuki Nakada<sup>1\*</sup>, Izumi Yamamoto<sup>1</sup>, Munenari Itoh<sup>2</sup>, Yusuke Koike<sup>3</sup>, Akimitsu Kobayashi<sup>1</sup>, Jun Miki<sup>3</sup>, Hiroki Yamada<sup>3</sup>, Takahiro Kimura<sup>3</sup>, Shinya Saito<sup>4</sup>, Kokichi Sugano<sup>4</sup>, Shigeki Sekine<sup>5</sup>, Hiroyasu Yamamoto<sup>1</sup>, Akihiko Asahina<sup>2</sup> and Takashi Yokoo<sup>1</sup>

## Abstract

**Background:** Sebaceous carcinoma is a rare but progressive malignant skin cancer, and the incidence is approximately five times higher in post-transplant patients than in people who have not received kidney transplants. Sebaceous carcinoma is sometimes found concurrently with visceral cancers and a genetic abnormality, Muir–Torre syndrome. We report the case of a female kidney transplant recipient with sebaceous carcinoma concurrent with colon cancer 10 years after transplantation.

**Case presentation:** A 43-year-old woman was admitted due to a rapidly progressive tumor on her head. Histologically, the tumor was diagnosed as sebaceous carcinoma. We diagnosed her with Muir–Torre syndrome based on the following evidence: 1) high prevalence of microsatellite instability in gene locus assay, 2) absence of mismatch repair proteins in the sebaceous carcinoma on immunohistochemical analysis, and 3) a genetic mutation of 1226\_1227delAG in the MSH2 exon 7 in the lesion detected by DNA sequencing analysis. Several reports have shown an association between immunosuppressive agents and latent Muir–Torre syndrome progression. Therefore, the progression of colon cancer in this case originated from her genetic mutation for Muir–Torre syndrome and long-term use of immunosuppressive agents.

**Conclusion:** This case report not only highlights the importance of adequate diagnosis and therapy for Muir– Torre syndrome, but also suggests the further prevention of the development of malignant tumors in kidney transplant recipients. Physicians should be mindful that sebaceous carcinoma in kidney transplant recipients is highly concurrent with Muir–Torre syndrome.

**Keywords:** Sebaceous carcinoma, Muir–Torre syndrome, Microsatellite instability, Mismatch repair gene, Kidney transplant recipient

### Background

Sebaceous carcinoma (SC) is a very uncommon cutaneous appendageal tumor; it accounts for 0.2-4.6% of all malignant cutaneous neoplasms, and the estimated development rate is only one to two per one million individuals per year [1]. It can arise from any sebaceous gland in the skin in the periocular area and the head and

<sup>†</sup>Masahiro Tomonari and Mariko Shimada contributed equally to this work. <sup>1</sup>Division of Nephrology and Hypertension, Department of Internal Medicine, The Jikei University School of Medicine, 3-25-8, Nishi-shimbashi, Minato-ku, Tokyo 105-8461, Japan

Full list of author information is available at the end of the article

neck region. While little is known about the etiology of SC, a history of irradiation, immunosuppression, or familial retinoblastoma seem to be risk factors for its development [2]. A biopsy is essential to establish a diagnosis and differentiate it from other skin tumors, including other sebaceous neoplasms, adnexal tumors, and basal cell carcinoma [1]. The only curative treatment for SC is surgical resection, and chemotherapy and radio-therapy are optional but compensatory for advanced cases. Unfortunately, the prognosis of advanced stage SC is poor; patient survival is 50% at 5 years and 30% at 10 years [1].



© The Author(s). 2019 **Open Access** This article is distributed under the terms of the Creative Commons Attribution 4.0 International License (http://creativecommons.org/licenses/by/4.0/), which permits unrestricted use, distribution, and reproduction in any medium, provided you give appropriate credit to the original author(s) and the source, provide a link to the Creative Commons license, and indicate if changes were made. The Creative Commons Public Domain Dedication waiver (http://creativecommons.org/publicdomain/zero/1.0/) applies to the data made available in this article, unless otherwise stated.

<sup>\*</sup> Correspondence: nakadaya@jikei.ac.jp

Of note, occasional SC cases may be associated with Muir–Torre syndrome (MTS), a subtype of hereditary nonpolyposis colorectal cancer (HNPCC; Lynch syndrome) characterized by the association of at least one sebaceous skin tumor and at least one internal malignancy [3]. Among sebaceous neoplasms with MTS, the prevalence of SC is higher than in the general population (approximately 30%) [3]. Somatic or germline epi/genetic alteration of DNA mismatch repair (MMR) genes leads to loss of MMR function and increases lifetime risk of developing visceral tumors in MTS [3].

Here, we report a kidney transplant recipient with MTS who developed SC and colon cancer 10 years after transplantation. This case provides further insight into the association between the development of MTS/SC and receiving a transplant.

#### **Case presentation**

A 43-year-old woman was admitted to our hospital because of a tumor on the back of her head. She had undergone hemodialysis due to end-stage kidney disease caused by IgA nephropathy when she was 32 years old. The next year, she received an ABO-compatible livingrelated kidney transplant from her father. Her allograft kidney was maintained by immunosuppressive therapy consisting of tacrolimus, mycophenolate mofetil (MMF), and methylprednisolone. After transplantation, her serum creatinine level remained stable at 1.5 mg/dL. In addition, her serum trough level of tacrolimus was mostly controlled at 3 to 5 ng/ml after transplantation. The patient's clinical course is outlined in Fig. 1. Ten years after transplantation, she noticed a soft and compressible tumor on the left back of her head, and the major axis rapidly increased from 2 to 4 cm within 2 months (Fig. 2 A). Echography revealed the characteristics of the tumor, including border irregularity, heterogeneity, and hypervascularity, suggesting malignant

properties. Surgical resection of the tumor was then performed for diagnosis and treatment. Histological findings revealed solid aggregations of neoplastic cells that varied in size in the thickness of the dermis and subcutaneous tissue exclusively (Fig. 2 B). There were many luminal structures that varied in shape inside the aggregations. Coagulative necrosis containing eosinophilic products and lipid granules in the cytoplasm of the cells was demonstrated in alveolar structures of the tumor on hematoxylin-eosin staining (Fig. 2 C). In addition, a high rate of neoplastic cells was stained by Ki-67 (MIB-1 index, 22%), diagnosing the neoplasm as SC. To diagnose the MTS, further screening of visceral tumors was performed. The examinations revealed an early-stage adenocarcinoma in the transverse colon, which was

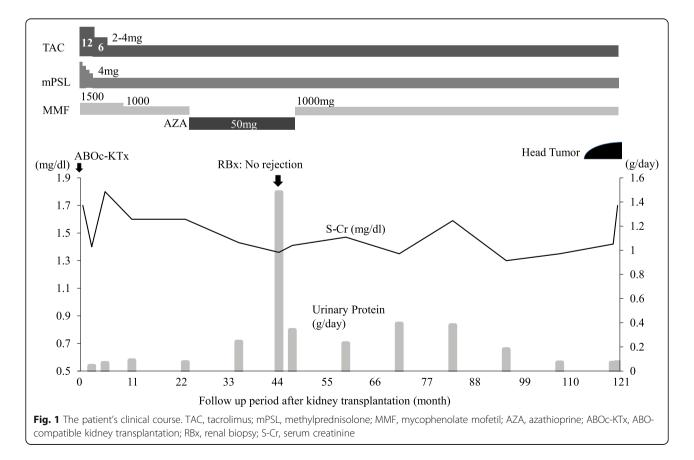

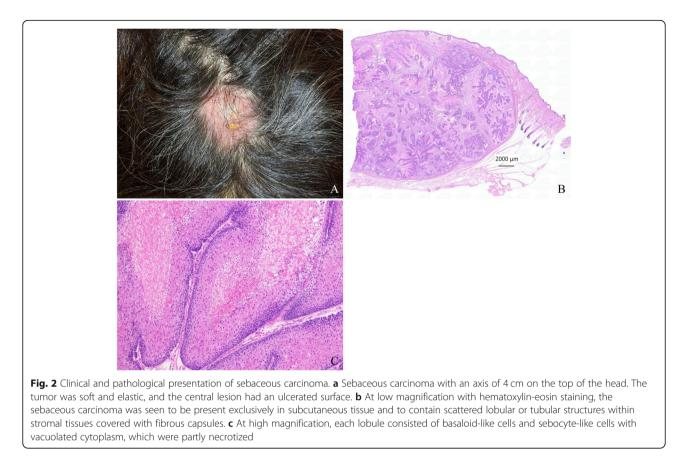

subsequently treated with endoscopic mucosal resection. To make a definite diagnosis of MTS, we performed the following examinations of the tumors: 1) MSI gene locus assay, 2) immunohistochemical staining with MMR gene proteins, and 3) DNA direct sequencing of MMR genes. We performed MSI gene locus assays with the Promega MSI Analysis System (Fig. 3), which consists of five mononucleotide repeat markers (BAT-25, BAT-26, NR-21, NR-24, and MONO-27) and two pentanucleotide markers (Penta C and Penta D). MSI in three of the seven markers was positive (MSI-H), indicating a high probability of MTS. HNPCC/MTS is induced by defective MMR due to germline mutations in any one of the DNA MMR genes. The deficiency of MMR is commonly demonstrated by the lack of any MMR proteins-MSH2, MSH6, MLH1, or PMS2-in neoplasms. The DNA MMR system mainly consists of two different heterodimers: MutSα (ex. MSH2-MSH6) and MutSβ (ex. MLH1-PMS2), and its defect, cause a dysfunction in the repair of base-base mismatches and small insertions and deletions, leading to the development of neoplasms [4]. Immunohistochemical staining demonstrated the disappearance of MMR gene proteins in neoplastic cells of both the SC and colon cancer. All four MMR gene proteins-MSH2, MSH6, MLH1, and PMS2-were positive in normal epidermis and sebocytes, while the neoplastic

cells of the SC were negative for MSH2 and MSH6 (Fig. 4). The colon cancer also exhibited the significant disappearance of two MMR gene proteins (MSH2, MSH6), but normal development of MLH1 and PMS2. Furthermore, the patient's familial history included only one brother with colon cancer, at 48 years of age. The patient's genetic assessment using real-time PCR/direct sequencing detected a germline mutation of c.1226\_ 1227delAG, p.Gln409ArgfsX7 in MSH2 exon 7, which was previously reported as the cause of HNPCC [5], and finally we diagnosed her with MTS. Thus, a low dose of everolimus, a mammalian target of rapamycin (mTOR) inhibitor, was administered and the serum trough level of tacrolimus dropped to 2 ng/ml at a dose of 1 mg/day to prevent further development of neoplasms due to MTS.

#### **Discussion and conclusions**

We report an unusual case of SC complicated with colon cancer 10 years after transplantation in a female kidney recipient. Immunohistochemical and genetic findings for these malignant tumors revealed a defect of DNA MMR gene proteins, the development of MSI, and the mutation of DNA MMR genes located in MSH2, which led to a diagnosis of MTS. This case should help address the possible role of immunosuppressive agents in the

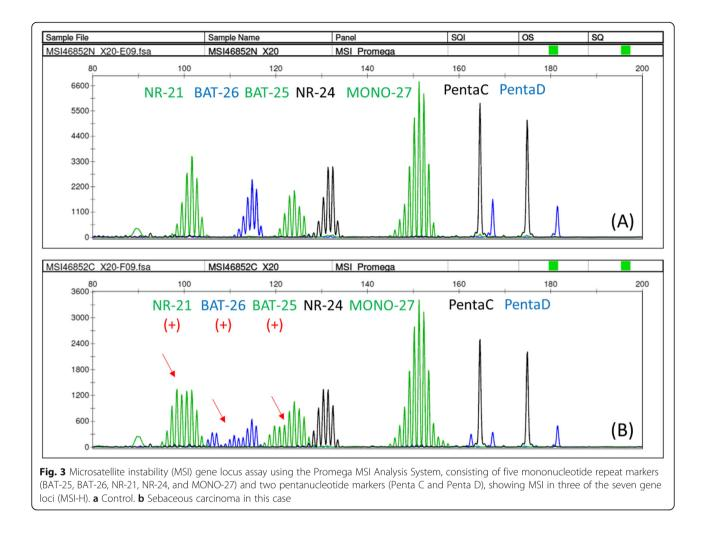

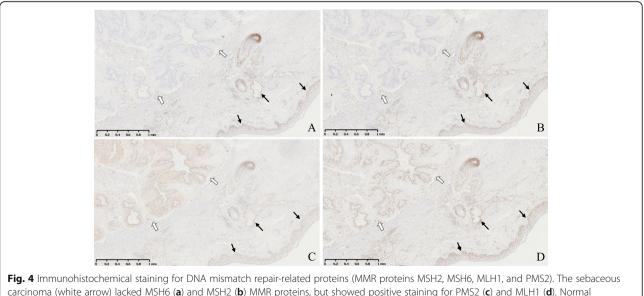

carcinoma (white arrow) lacked MSH6 (a) and MSH2 (b) MMR proteins, but showed positive staining for PMS2 (c) and MLH1 (d). Normal epidermis and sebocytes (black arrow) expressed all four MMR proteins

development of neoplasms, and potential cancer prevention strategies in kidney transplant recipients with MTS.

Immunosuppressive agents seem to be associated with an exceptionally high rate of sebaceous neoplasms compared with the rate in the normal population. Harwood et al. reported a systemic examination of cutaneous appendageal tumors and described the high frequency of sebaceous origin and malignancy in transplant recipients compared with the general population (30% vs. 6%; *P* < 0.0001 for sebaceous origin, 43.5% vs. 4.1%; *P* < 0.0001 for malignancy) [6]. Immunosuppressive agents cause a high prevalence of MSI [7]. Generally, MSI is characterized by the accumulation of numerous mutations across the genome, mainly in repetitive sequences (microsatellites) due to impaired MMR, and is a very useful screening marker because it is found in 60% of sebaceous malignant neoplasms as compared to only 3% of sebaceous hyperplasia [8].

In addition, Harwood et al. reported that exposure to azathioprine (AZA) induced a higher frequency of mutations in DNA MMR defect and SC development in vivo and in vitro, but the exact mechanism is unknown [7]. An experimental genetic Msh2 knockout mouse model provided evidence that AZA-treated Msh2(+/-) mice developed diffuse lymphomas lacking Msh2 expression and displaying MSI due to somatic inactivation of the functional Msh2 allele by loss of heterozygosity or mutation [9]. These results suggest that AZA played an important role in the carcinogenesis in our case because the patient took AZA for 2 years, starting 3 years after kidney transplantation. The evidence described above suggests that MTS might have been unmasked due to the influence of immunosuppressive agents.

The optimal method for preventing the development of neoplasms in transplant recipients with MTS remains unclear. Calcineurin inhibitors (CNI), such as cyclosporine A and tacrolimus, influence tumor progression via TGF- $\beta$ 1 and VEGF overexpression, and were shown to induce tumor invasion metastasis and angiogenesis in vivo and in vitro [10, 11]. These drugs also inhibit nucleotide excision repair (NER), another DNA repair mechanism, resulting in cutaneous carcinogenesis [12]. In comparison, mTOR inhibitors, including sirolimus and everolimus, decreased the incidence of cancer by blocking cell proliferation via mTOR suppression and the expression of inhibitors of cell cyclecontrolling cyclin (e.g., p27kip1) [11]. These findings suggest a potential anti-carcinogenic effect if a patient is switched from a CNI to an mTOR inhibitor. In one reported case, changing from tacrolimus to sirolimus markedly decreased the formation of cutaneous neoplasms in a kidney transplant recipient with unrecognized MTS [13]. Further studies are needed to better understand the association between immunosuppressive agents and the development of neoplasms in MTS-positive transplant recipients.

Patients diagnosed with MTS and at-risk family members have increased risk of the development of multiple neoplasms. In fact, MSH2/MLH1 gene mutation carriers, as in our case, have a lifetime risk of colorectal cancer ranging from 22 to 74% [14]. Therefore, preventive cancer screening should be performed in these individuals as well as in patients with HNPCC, according to the guidelines for cancer surveillance. The guidelines proposed by the American College of Gastroenterology include the following recommendations: Colonoscopy for colorectal cancer at least every 2 years beginning between the ages of 20 to 25 years, endometrial biopsy and transvaginal ultrasound annually for endometrial cancer and ovarian cancer beginning between the ages of 30 to 35 years, esophagogastroduodenoscopy with gastric biopsy for gastric and duodenal cancer between the ages of 30 to 35 years, and treatment of Helicobacter pylori infection when found [14]. Accordingly, such cancer surveillance and genetic studies should be performed not only for the patient but also for at-risk family members, especially, in this case, her brother with colorectal cancer at the relatively young age of 45 years.

In conclusion, we report the case of kidney transplant recipient with SC concurrent with colon cancer due to MTS. The causes of the neoplasms in this case seem to be multifactorial. Whether the patient should be switched from a CNI to an mTOR inhibitor remains unclear; thus, further observation should be performed to prevent the development of neoplasms.

#### Abbreviations

AZA: Azathioprine; CNI: Calcineurin inhibitor; HNPCC: Hereditary nonpolyposis colorectal cancer; MMF: Mycophenolate mofetil; MMR: Mismatch repair; MSI: Microsatellite instability; mTOR: Mammalian target of rapamycin; MTS: Muir–Torre syndrome; NER: Nucleotide excision repair; SC: Sebaceous carcinoma

#### Acknowledgements

We appreciate the support provided by Drs. Shigeharu Hamatani, Harumi Iwamoto, and Mayo Nakamura (Department of Pathology, The Jikei University of Medicine, Tokyo, Japan), who provided pathological and gross figures of the sebaceous carcinoma and colon cancer in this case, and helpful comments on the tumor findings. We especially thank Dr. Aikou Okamoto (Professor, Department of Obstetrics and Gynecology, The Jikei University School of Medicine, Tokyo, Japan), who provided antibodies for the immunohistochemical staining of MMR gene proteins. Mr. Yosuke Furui (FALCO Biosystems, Kyoto, Japan) provided detailed data from the microsatellite instability test for our case.

#### Authors' contributions

MT and MS participated in the clinical practice and drafted the manuscript. YN, IY, and AK participated in the patient's care and revised the manuscript. MI helped with the diagnosis and treatment of the sebaceous carcinoma and revised the manuscript. YK, JM, HY, and TK performed the kidney transplantation and interpreted the patient data. SS and KS performed and evaluated the MSI and real-time PCR/direct sequencing assays. SSe performed the pathological evaluation. HYamam is an outpatient physician and reviewed the manuscript. AA and TY are the divisional directors and reviewed the manuscript. AII authors contributed to the preparation of the manuscript and approved the final version.

#### Funding

No funding was obtained for this study.

#### Availability of data and materials

The data that support the findings of this study are available from the corresponding author, YN, upon reasonable request.

#### Ethics approval and consent to participate

Not applicable.

#### Consent for publication

Written informed consent was obtained from the patient for the publication of this case report and accompanying images.

#### **Competing interests**

The authors declare that they have no competing interest associated with this work.

#### Author details

<sup>1</sup>Division of Nephrology and Hypertension, Department of Internal Medicine, The Jikei University School of Medicine, 3-25-8, Nishi-shimbashi, Minato-ku, Tokyo 105-8461, Japan. <sup>2</sup>Department of Dermatology, The Jikei University School of Medicine, Tokyo, Japan. <sup>3</sup>Department of Urology, The Jikei University School of Medicine, Tokyo, Japan. <sup>4</sup>Oncogene Research Unit/ Cancer Prevention Unit, Tochigi Cancer Center Research Institute, Tochigi, Japan. <sup>5</sup>Division of Pathology and Clinical Laboratories, National Cancer Center Hospital, Tokyo, Japan.

#### Received: 17 April 2019 Accepted: 15 October 2019 Published online: 29 October 2019

#### References

- Knackstedt T, Samie FH. Sebaceous carcinoma: a review of the scientific literature. Curr Treat Options in Oncol. 2017;18(8):47.
- Kyllo RL, Brady KL, Hurst EA. Sebaceous carcinoma: review of the literature. Dermatol Surg. 2015;41(1):1–15.
- John AM, Schwartz RA. Muir–Torre syndrome (MTS): an update and approach to diagnosis and management. J Am Acad Dermatol. 2016; 74(3):558–66.
- Umar A, Risinger JI, Hawk ET, Barrett JC. Testing guidelines for hereditary non-polyposis colorectal cancer. Nat Rev Cancer. 2004;4(2):153–8.
- Goodfellow PJ, Billingsley CC, Lankes HA, Ali S, Cohn DE, Broaddus RJ, et al. Combined microsatellite instability, MLH1 methylation analysis, and immunohistochemistry for lynch syndrome screening in endometrial cancers from GOG210: an NRG oncology and gynecologic oncology group study. J Clin Oncol. 2015;33(36):4301–8.
- Harwood CA, McGregor JM, Swale VJ, Proby CM, Leigh IM, Newton R, et al. High frequency and diversity of cutaneous appendageal tumors in organ transplant recipients. J Am Acad Dermatol. 2003;48(3):401–8.
- Harwood CA, Swale VJ, Bataille VA, Quinn AG, Ghali L, Patel SV, et al. An association between sebaceous carcinoma and microsatellite instability in immunosuppressed organ transplant recipients. J Invest Dermatol. 2001; 116(2):246–53.
- Kruse R, Rütten A, Schweiger N, Jakob E, Mathiak M, Propping P, et al. Frequency of microsatellite instability in unselected sebaceous gland neoplasias and hyperplasias. J Invest Dermatol. 2003;120(5):858–64.
- Chalastanis A, Penard-Lacronique V, Svrcek M, Defaweux V, Antoine N, Buhard O, et al. Azathioprine-induced carcinogenesis in mice according to Msh2 genotype. J Natl Cancer Inst. 2010;102(22):1731–40.
- Maluccio M, Sharma V, Lagman M, Vyas S, Yang H, Li B, et al. Tacrolimus enhances transforming growth factor-beta1 expression and promotes tumor progression. Transplantation. 2003;76(3):597–602.
- Guba M, Graeb C, Jauch KW, Geissler EK. Pro- and anti-cancer effects of immunosuppressive agents used in organ transplantation. Transplantation. 2004;77(12):1777–82.
- Kuschal C, Thoms KM, Schubert S, Schäfer A, Boeckmann L, Schön MP, et al. Skin cancer in organ transplant recipients: effects of immunosuppressive medications on DNA repair. Exp Dermatol. 2012;21(1):2–6.
- Levi Z, Hazazi R, Kedar-Barnes I, Hodak E, Gal E, Mor E, et al. Switching from tacrolimus to sirolimus halts the appearance of new sebaceous neoplasms in Muir–Torre syndrome. Am J Transplant. 2007;7(2):476–9.

 Syngal S, Brand RE, Church JM, Giardiello FM, Hampel HL, Burt RW, American College of Gastroenterology. ACG clinical guideline: genetic testing and management of hereditary gastrointestinal cancer syndromes. Am J Gastroenterol. 2015;110(2):223–62.

#### **Publisher's Note**

Springer Nature remains neutral with regard to jurisdictional claims in published maps and institutional affiliations.

#### Ready to submit your research? Choose BMC and benefit from:

- fast, convenient online submission
- · thorough peer review by experienced researchers in your field
- rapid publication on acceptance
- support for research data, including large and complex data types
- gold Open Access which fosters wider collaboration and increased citations
- maximum visibility for your research: over 100M website views per year

#### At BMC, research is always in progress.

Learn more biomedcentral.com/submissions

