CASE REPORT

BMC Nephrology

Open Access

Pathophysiological clinical features of an infant with hypertension secondary to multicystic dysplastic kidney: a case report



Keisuke Sugimoto^{1*}, Takuji Enya¹, Kensuke Joh², Kohei Miyazaki¹, Tomoki Miyazawa¹, Rina Ohshima¹, Satoshi Marutani¹, Takemura Tsukasa³ and Mitsuru Okada¹

Abstract

Background: The association of hypertension with congenital renal hypoplasia has been established. We report a case of an infant who underwent nephrectomy for hypertension.

Case presentation: Magnetic resonance imaging for the mother revealed fetal renal masses, and fetal multicystic dysplastic kidney was suspected. Following birth, the baby developed hypertension. Numerous investigations revealed that the left kidney was non-functional, and she was initiated on benazepril hydrochloride. However, because the drug response was poor, the left kidney was removed at the age of 7 months. Examination of the renal specimen revealed abrupt transition from normal to atrophic cortex with lobar atrophy and cysts. Tubular atrophy, marked abnormal blood vessels with wall thickening, gathered immature glomeruli, and parenchymal destruction were observed. Renin was partially localized in the proximal tubules and the parietal epithelium of the Bowman's capsule in the immature glomeruli. We speculated that an abnormal vascular structure and irregular renin localizations may be the cause of hypertension. Serum renin and aldosterone levels gradually reduced post-surgery, reaching normal levels on the 90th postoperative day. A long follow-up is needed due to the possibility of the child developing hypertension in the future.

Conclusion: This is a case of an infant with MCDK, which discusses the clinicopathological features based on the pathophysiological analysis, including renin evaluation.

Keywords: Multiple cystic dysplastic kidney, Nephrectomy, Hypertension

Background

The prevalence of hypertension in children and adolescents is 1-5% [1, 2]. Unlike adult hypertension, which is usually primary, childhood hypertension is generally secondary to an underlying disorder [3, 4]. Renal diseases are the main causes of severe hypertension in children and adolescents [4]. A previous study reported that perinatal risk factors and secondary causes, such as renal disease, are responsible

* Correspondence: ksugimo@med.kindai.ac.jp

Full list of author information is available at the end of the article



for neonatal hypertension [5]. Severe hypertension may result from different causes such as cardiac output dysfunction and peripheral vascular resistance [4].

Multicystic dysplastic kidney (MCDK) is one of the common renal cystic diseases that are identified as congenital anomalies of the kidney and urinary tract. It is estimated to occur in 1 in every 4300 live births [6, 7]. While the pathogenesis of this disorder remains unclear, it is considered to involve failure of the ureteric bud to integrate and branch appropriately into the metanephros during development in early childhood [8]. Because MCDK tends to involute (in appropriately 40% of cases),

© The Author(s). 2021 **Open Access** This article is licensed under a Creative Commons Attribution 4.0 International License, which permits use, sharing, adaptation, distribution and reproduction in any medium or format, as long as you give appropriate credit to the original author(s) and the source, provide a link to the Creative Commons licence, and indicate if changes were made. The images or other third party material in this article are included in the article's Creative Commons licence, unless indicated otherwise in a credit line to the material. If material is not included in the article's Creative Commons licence and your intended use is not permitted by statutory regulation or exceeds the permitted use, you will need to obtain permission directly from the copyright holder. To view a copy of this licence, visit http://creativecommons.org/licenses/by/4.0/. The Creative Commons Public Domain Dedication waiver (http://creativecommons.org/publicdomain/zero/1.0/) applies to the data made available in this article, unless otherwise stated in a credit line to the data.

¹Department of Pediatrics, Kindai University Faculty of Medicine, 377-2 Ohno-higashi, Osakasayama-shi, Osaka 589-8511, Japan

the prognosis of simple MCDK (defined as unilateral renal dysplasia without additional genitourinary abnormalities) is generally good [9]. However, several studies have reported a risk of hypertension in patients with MCDK [10, 11]; for instance, the Multicystic Kidney Registry reported mild hypertension in 4 out of 260 individuals (1.5%) with MCDK [12]. It is believed that distortion of the renal architecture leads to structural damage and tubular dysfunction, and results in activation of the renin-angiotensin-aldosterone system (RAAS) in polycystic kidney disease. Herein, we report a case of an infant with MCDK, and describe its clinicopathological features based on the pathophysiological analysis (including renin evaluation).

Case presentation

The patient was a 13-year-old Japanese girl with no family history of renal disease or hypertension. There was no history of medication with non-steroidal antiinflammatory drugs or RAAS inhibitors during her mother's pregnancy. Prenatal ultrasonography revealed an abdominal mass lesion in the fetus. At around 26 weeks of gestation, the mother underwent magnetic resonance imaging (MRI), which revealed fetal renal mass lesions indicative of MCDK (Fig. 1a). The patient was naturally delivered at full term; her birth weight was 3076 g. General laboratory examinations did not reveal any clinical abnormalities; therefore, the mother and patient were discharged. However, the patient presented with increasing blood pressure around 1 month after birth, and gradually developed hypertension. On admission at 6 months of age, her development was observed to be normal. Physical examination also revealed normal weight and height without surface malformation. Blood pressure was checked multiple times and was 110/80 mmHg on the first day of admission. Urinalysis demonstrated no proteinuria, hematuria, and glycosuria. Serum sodium (138 mEq/L), potassium (4.8 mEq/L) and calcium (11.7 mg/dL) results and the serum creatinine level (0.25 mg/dL) were normal. Elevated plasma renin activity (17.1 ng/mL/hr.; normal: 0.2–2.3 ng/mL/hr) and serum aldosterone levels (731 pg/mL; normal: 29.2-159.0 pg/ mL) were observed. Brain MRI demonstrated no signs of microvascular lesions. Abdominal ultrasonography revealed left renal hypoplasia without scarring on the kidney surface. MRI revealed an atrophic left kidney with multiple cysts (Fig. 1c) and no sign of adrenal enlargement. Renal DTPA scintigraphy with Tc-99 m dimercaptosuccinic acid revealed differential glomerular filtration rates (GFR) of 68 mL/min and 7 mL/min for the right and left kidney, respectively, suggesting that the left kidney was nonfunctional. These findings suggested small vessel renovascular hypertension, although neither large vessel renovascular stenosis nor obstruction

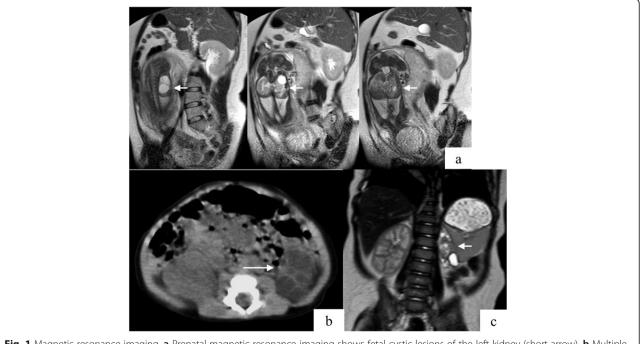

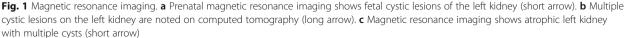

was observed during MRI. She was initiated on benazepril hydrochloride (0.03 mg/kg/day); however, because the response to the drug was poor, the left kidney was removed at the age of 7 months. Analysis of the renal specimen revealed interstitial fibrosis, cell invasion, and marked arterial wall thickening; glomeruli and tubular formation were absent in the same region (Fig. 2a and b). Diffuse immature glomerulus was observed in the cortex area that was retained partially (Fig. 2c). Fibromuscular tissue proliferation was observed around the renal calyx (Fig. 2d). Immunohistochemical staining with anti-renin antibody revealed that renin was partially localized in the proximal tubules and the parietal epithelium of the Bowman's capsule in the immature glomeruli (Fig. 2e and f). The blood pressure normalized after the nephrectomy. The renin and aldosterone levels also gradually reduced to 3.4 ng/mL/hr. and 94.2 pg/mL, respectively, reaching normal levels on the 90th postoperative day. The serum creatinine level and eGFR at the latest examination were 0.56 mg/dL and 129 ml/min/ 1.73 m2, respectively. The baby undergoes routine check-up with blood pressure monitoring and is currently not on any medications.

Pathologic analysis

Briefly, the kidney specimens were fixed in 10% neutral buffer formalin, and were embedded in paraffin for light microscopy analysis with routine staining with hematoxylin and eosin, periodic acid-Schiff, Masson's trichrome, and periodic acid-methenamine-silver stains. For renin staining,

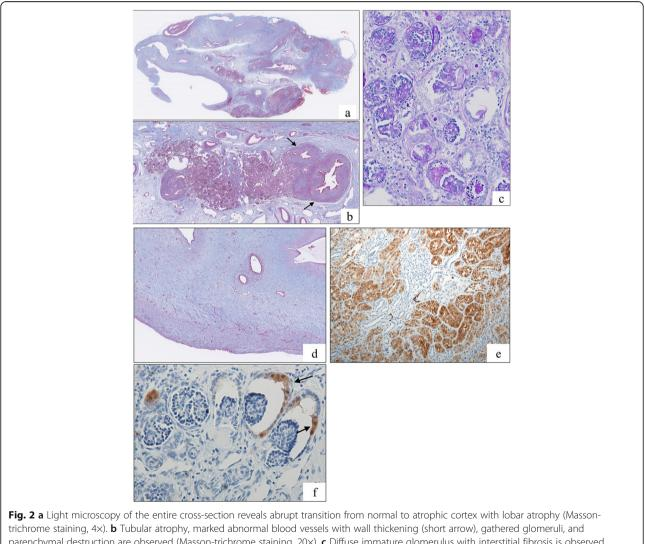

trichrome staining, 4×). **b** Tubular atrophy, marked abnormal blood vessels with wall thickening (short arrow), gathered glomeruli, and parenchymal destruction are observed (Masson-trichrome staining, 20×). **c** Diffuse immature glomerulus with interstitial fibrosis is observed (Periodic acid-Schiff staining, 250×). **d** Fibromuscular tissue proliferation is observed around the renal calyx (Masson-trichrome staining, 40×). **e**, **f** Renin localized partially in the proximal tubules and the parietal epithelium of the Bowman's capsule in the immature glomeruli (short arrow) (Renin antibody staining, 200×)

Discovery Ultra Autostainer (Ventana Medical Systems, Inc. Tucson, AZ, USA) with I-VIEW DAB kit was used on paraffin-embedded specimens. Following deparaffinization and antigen retrieval (CC1 Mild), mouse anti-renin antibodies (clone 411,507) (R & D Systems) were used as the primary antibody with \times 100 dilution for 32 min. For a negative control, normal mouse IgG1 (R & D Systems) was used on the same specimen. In order to compare the present case with other cases concerning the distribution of renin at the vascular pole of the glomerulus, a case of diabetes mellitus glomerulopathy at the same age without hypertension was used.

Discussion and conclusions

MCDK is the most common cause of cystic disease in children and is one of the most commonly detected anomalies on prenatal ultrasound [13]. It is characterized by replacement of the normal kidney tissue with numerous cysts, undifferentiated epithelium, and primitive ducts surrounded by fibromuscular connective tissue [14, 15]. In the present case, renal MRI detected renal cyst formation, leading us to diagnose the infant with MCDK, which is a potential cause of hypertension after birth. A 2005 meta-analysis revealed that the risk of hypertension among such children was actually less than that observed in the general population (0.54% vs. 1-4.5% between the ages of four and adolescence) [6]. Eickmeyer et al. reported that 9 of the 301 patients analyzed developed hypertension throughout the follow-up period, constituting the 3% incidence of hypertension observed [11]. Furthermore, the occurrence of hypertension in the present MCDK population was found to be consistent with that quoted in the general pediatric population, and is unlikely to warrant aggressive subspecialty follow-up for uncomplicated MCDK. Multiple studies on children with MCDK have revealed similar results [16-18].

One of the mechanism of hypertension in some cases include elevated renin levels, while in some cases, renin levels are normal [19-21]. In our case, both renin and aldosterone levels were remarkably elevated after birth. Nephrectomy performed for hypertension is not always curative, and there are no specific guidelines for performing a nephrectomy for MCDK. In a retrospective study from Turkey, 20 cases with MCDK underwent nephrectomy; the indication for nephrectomy was hypertension in four patients, abdominal mass in six patients, and recurrent urinary infection in the remaining 10 patients [22]. Conversely, Oliveria et al. reported the case of a newborn girl with MCDK whose blood pressure levels improved spontaneously at 10 months of age [23]. In our case, nephrectomy was performed because the response to an antihypertensive drug was poor. The postoperative clinical course was good in our case as well as in other cases that underwent nephrectomy. Several studies have reported the resolution of hypertension following the removal of a unilateral poorly or nonfunctioning kidney (including MCDK), permitting cessation or diminution of antihypertensives [24-26]. In our case, the blood pressure normalized with decreasing renin and aldosterone levels after nephrectomy, as in previous reports. Urinary malformations in MCDK patients consist of vesicoureteral reflux (VUR), ureteropelvic junction obstruction, and kidney stones. Contralateral VUR is the most common urological anomaly in MCDK, and ipsilateral VUR might also be present [27]. In our case, existence of VUR was unclear because voiding cystourethrography was not performed. MRI revealed that the renal abnormality existed during pregnancy, suggesting that VUR may not be the main cause of segmental hypoplasia. Even in cases without VUR, unilateral renal agenesis including MCDK is suggestive of immature kidney development, such as a reduced number of nephrons [28, 29]. Furthermore, hypertension is caused by anomalies of the kidney; remarkable arterial wall thickening in particular leads to an increase in the peripheral vascular resistance [19]. In our case, a diffuse immature glomerulus was observed in the cortex area containing interstitial fibrosis and multicysts, which is consistent with the findings of previous reports. Small arteries were observed to be connected to the interlobular arteries, extending like vines in the fibrous areas. Furthermore, most of the renal parenchyma was replaced by collagen fibers. The site of renin production is usually the vascular polar macula densa; in our case, renin was partially localized in the proximal tubules and the parietal epithelium of the Bowman's capsule in the immature glomeruli. Abdulhannan et al. reported a similar case of a 2-month-old girl; however the serum renin and the renin expression in the renal specimen were not evaluated [30]. Furthermore, proximal tubular production of renin in the transgenic mice can result in a systemic increase in arterial pressure [31]. We demonstrated that an abnormal renal structure (including abnormal small arteries) and irregularly renin localizations in the proximal tubules and the parietal epithelium of the Bowman's capsule in the immature glomeruli. These data may help to explain that these abnormalities account for the child's hypertension.

In conclusion, the risk of chronic renal insufficiency or end-stage renal disease at 5 years of age in simple MCDK patients is less than that of complex MCDK [9]. The infant in our case did not present with urinary tract infection, proteinuria, or renal insufficiency. However, although the blood pressure is currently stable, a long follow-up is needed due to the possibility of developing hypertension in the future, because a contralateral renal tissue is not always normal [32, 33].

Abbreviations

GFR: Glomerular filtration rate; MCDK: Multiple cystic dysplasia kidney; MRI: Magnetic resonance imaging; VUR: Vesicoureteral reflux

Acknowledgments

We would like to express our sincere appreciation to the patient's parents for their permission to publish this case. The authors would like to thank Editage for the English language review.

Authors' contributions

KS wrote the manuscript and conducted the literature review. RO and SM assisted in the collection and interpretation of clinical and laboratory data. TE, TM, and KM performed the renal biopsy and histological examinations. KJ performed the histological analysis and advised on the interpretation of the results. TT and MO critically reviewed the manuscript and supervised the entire study. All authors read and approved the final manuscript.

Funding

The authors declare that no grant support was received for this study.

Availability of data and materials

Not applicable.

Ethics approval and consent to participate

Consent was obtained from a parent or guardian on behalf of any participants under the age of 16. The study was conducted in accordance with the ethical principles of the Declaration of Helsinki.

Consent for publication

Written informed consent was obtained from the patient and her parent for publication of this case report and accompanying images.

Competing interests

The authors declare that they have no competing interests.

Author details

¹Department of Pediatrics, Kindai University Faculty of Medicine, 377-2 Ohno-higashi, Osakasayama-shi, Osaka 589-8511, Japan. ²Department of Pathology, Jikei University School of Medicine, Minato-ku, Tokyo, Japan. ³Department of Pediatrics, Kushimoto Municipality Hospital, Higashimuro-gun, Wakayama, Japan.

Received: 29 September 2020 Accepted: 19 January 2021 Published online: 05 February 2021

References

- 1. Norwood VF. Hypertension. Pediatr Rev. 2002;23:197–208.
- Sorof JM, Lai D, Turner J, Poffenbarger T, Portman RJ. Overweight, ethnicity, and the prevalence of hypertension in school-aged children. Pediatrics. 2004;113:475–82.
- Bayazit AK, Yalcinkaya F, Cakar N, Duzova A, Bircan Z, Bakkaloglu A, et al. Reno-vascular hypertension in childhood: a nationwide survey. Pediatr Nephrol. 2007;22:1327–33.
- Flynn JT, Tullus K. Severe hypertension in children and adolescents: pathophysiology and treatment. Pediatr Nephrol. 2009;24:1101–12.
- Gupta-Malhotra M, Banker A, Shete S, Hashmi SS, Tyson JE, Barratt MS, et al. Essential hypertension vs. secondary hypertension among children. Am J Hypertens. 2015;28:73–80.
- Narchi H. Risk of hypertension with multicystic kidney disease: a systematic review. Arch Dis Child. 2005;90:921–4.
- Atiyeh B, Husmann D, Baum M. Contralateral renal abnormalities in multicystic-dysplastic kidney disease. J Pediatr. 1992;121:65–7.
- Matsell DG, Bennett T, Goodyer P, Goodyer C, Han VK. The pathogenesis of multicystic dysplastic kidney disease: insights from the study of fetal kidneys. Lab Investig. 1996;74:883–93.
- 9. Feldenberg LR, Siegel NJ. Clinical course and outcome for children with multicystic dysplastic kidneys. Pediatr Nephrol. 2000;14:1098–101.
- Mansoor O, Chandar J, Rodriguez MM, Abitbol CL, Seeherunvong W, Freundlich M, et al. Long-term risk of chronic kidney disease in unilateral multicystic dysplastic kidney. Pediatr Nephrol. 2011;26:597–603.

- Eickmeyer AB, Casanova NF, He C, Smith EA, Wan J, Bloom DA, et al. The natural history of the multicystic dysplastic kidney—is limited follow-up warranted? J Pediatr Urol. 2014;10:655–61.
- 12. Wacksman J, Phipps L. Report of the multicystic kidney registry: preliminary findings. J Urol. 1993;150:1870–2.
- Sarhan OM, Alghanbar M, Alsulaihim A, Alharbi B, Alotay A, Nakshabandi Z. Multicystic dysplastic kidney: impact of imaging modality selection on the initial management and prognosis. J Pediatr Urol. 2014;10:645–9.
- Al-Khaldi N, Watson AR, Zuccollo J, Twining P, Rose DH. Outcome of antenatally detected cystic dysplastic kidney disease. Arch Dis Child. 1994; 70:520–2.
- Krzemień G, Roszkowska-Blaim M, Kostro I, Wojnar J, Karpińska M, Sekowska R. Urological anomalies in children with renal agenesis or multicystic dysplastic kidney. J Appl Genet. 2006;47:171–6.
- Okada T, Yoshida H, Matsunaga T, Kouchi K, Ohtsuka Y, Saitou T, et al. Multicystic dysplastic kidney detected by prenatal ultrasonography: natural history and conservative management. Pediatr Surg Int. 2003;19:207–10.
- Tiryaki S, Alkac AY, Serdaroglu E, Bak M, Avanoglu A, Ulman I. Involution of multicystic dysplastic kidney: is it predictable? J Pediatr Urol. 2013;9:344–7.
- Weinstein A, Goodman TR, Iragorri S. Simple multicystic dysplastic kidney disease: end points for subspecialty follow-up. Pediatr Nephrol. 2008;23:111–6.
- Tokunaka S, Osanai H, Hashimoto H, Takamura T, Yachiku S, Mori Y. Severe hypertension in infant with unilateral hypoplastic kidney. Urology. 1987;29: 618–20.
- Delaney D, Kennedy SE, Tobias VH, Farnsworth RH. Congenital unilateral renal tubular dysgenesis and severe neonatal hypertension. Pediatr Nephrol. 2009;24:863–7.
- 21. Godard C, Vallotton MB, Broyer M. Plasma renin activity in segmental hypoplasia of the kidneys with hypertension. Nephron. 1973;11:308–17.
- Aytaç B, Sehitoğlu I, Vuruskan H. Multicystic dysplastic kidney: four-year evaluation. Turk Patoloji Derg. 2011;27:210–4.
- Oliveira EA, Silva A, Rabelo E, Filgueiras MF, Pereira AK, Mesquita FM. Spontaneous improvement of hypertension in multicystic dysplastic kidney: a case report. Pediatr Nephrol. 2002;17:954–8.
- Schlomer BJ, Smith PJ, Barber TD, Baker LA. Nephrectomy for hypertension in pediatric patients with a unilateral poorly functioning kidney: a contemporary cohort. J Pediatr Urol. 2011;7:373–7.
- Husmann DA. Renal dysplasia: the risks and consequences of leaving dysplastic tissue in situ. Urology. 1998;52:533–6.
- Snodgrass WT. Hypertension associated with multicystic dysplastic kidney in children. J Urol. 2000;164:472–3.
- Aslam M, Watson AR. Unilateral multicystic dysplastic kidney: long term outcomes. Arch Dis Child. 2006;91:820–3.
- Keller G, Zimmer G, Mall G, Ritz E, Amann K. Nephron number in patients with primary hypertension. N Engl J Med. 2003;348:101–8.
- Seeman T, Patzer L, John U, Dušek J, Vondrák K, Janda J, et al. Blood pressure, renal function, and proteinuria in children with unilateral renal agenesis. Kidney Blood Press Res. 2006;29:210–5.
- Abdulhannan P, Stahlschmidt J, Subramaniam R. Multicystic dysplastic kidney disease and hypertension: clinical and pathological correlation. J Pediatr Urology. 2011;7:566–8.
- Lavoie JL, Lake-Bruse KD, Sigmund CD. Increased blood pressure in transgenic mice expressing both human renin and angiotensinogen in the renal proximal tubule. Am J Physiol Renal Physiol. 2004;286:F965–71.
- Webb NJ, Lewis MA, Bruce J, Gough DC, Ladusans EJ, Thomson AP, et al. Unilateral multicystic dysplastic kidney: the case for nephrectomy. Arch Dis Child. 1997;76:31–4.
- Kuwertz-Broeking E, Brinkmann OA, Von Lengerke HJ, Sciuk J, Fruend S, Bulla M, et al. Unilateral multicystic dysplastic kidney: experience in children. BJU Int. 2004;93:388–92.

Publisher's Note

Springer Nature remains neutral with regard to jurisdictional claims in published maps and institutional affiliations.