# **CASE REPORT**

# **Open Access**



# Systemic sclerosis complicated with renal thrombotic microangiopathy: a case report and literature review

Weiwei Kong<sup>†</sup>, Yaomin Wang<sup>†</sup>, Huiping Wang, Qin Zhou, Jianghua Chen and Fei Han<sup>\*</sup>

# Abstract

**Background:** Systemic sclerosis (SSc) may overlap with other connective tissue diseases, which is named overlap syndrome. Scleroderma renal crisis (SRC) is a rare but severe complication of SSc. SSc related thrombotic microangiopathy (SSc-TMA) is an infrequent pathology type of SRC, while SSc-TMA accompanied by overlap syndrome is very rare.

**Case presentation:** This study reported a case of acute kidney injury (AKI) accompanied with overlap syndrome of SSc, systemic lupus erythematosus (SLE) and polymyositis (PM). The renal pathology supported the diagnosis of SSc-TMA but not SLE or PM-related renal injury, characterized by renal arteriolar thrombosis, endothelial cells edema, little cast in tubules and mild immune complex deposition. The primary TMA related factors (ADAMTS13 and complement H factor) were normal. Thus, this case was diagnosed as secondary TMA associated with SSc. The patient was treated with renin angiotensin system inhibitors, sildenafil, supportive plasma exchange/dialysis, and rituximab combined with glucocorticoids. After 2 months of peritoneal dialysis treatment, her renal function recovered and dialysis was stopped.

**Conclusion:** This study presented a case of SSc-TMA with overlap syndrome. Rituximab can be used as a treatment option in patients with high SRC risk or already manifesting SRC.

Keywords: Overlap syndrome, Scleroderma renal crisis, Systemic sclerosis, Thrombotic microangiopathy, Case report

# Background

Overlap syndrome is defined as an entity that satisfies the classification criteria of at least two connective tissue diseases (CTDs) occurring at the same time or at different times in the same patient. CTDs include systemic lupus erythematosus (SLE), rheumatoid arthritis (RA), systemic sclerosis (SSc), polymyositis/dermatomyositis (PM/DM),

and Sjögren syndrome (SS). CTDs can overlap in various ways. The most observed overlap syndrome is the combination of two CTDs. However, the combination of three different CTDs, such as SLE, SSC, and PM in our case, was rarely reported [1].

Scleroderma renal crisis (SRC) is a rare (seen in 5 to 10% of SSc patients) but severe complication of SSc. According to histopathological changes, SRC can be divided into 2 types, narrowly defined SRC (nd-SRC) and SSc-associated thrombotic microangiopathy (TMA). nd-SRC is a typical type of SRC, which shows acute renal failure and abrupt onset of moderate-to-significant hypertension. The pathology of nd-SRC shows injured endothelial cells and subsequent intimal thickening in the arcuate and interlobular arteries. SSc-TMA is a rare type of SRC, with increased serum creatinine,



© The Author(s) 2022. **Open Access** This article is licensed under a Creative Commons Attribution 4.0 International License, which permits use, sharing, adaptation, distribution and reproduction in any medium or format, as long as you give appropriate credit to the original author(s) and the source, provide a link to the Creative Commons licence, and indicate if changes were made. The images or other third party material in this article are included in the article's Creative Commons licence, unless indicated otherwise in a credit line to the material. If material is not included in the article's Creative Commons licence and your intended use is not permitted by statutory regulation or exceeds the permitted use, you will need to obtain permission directly from the copyright holder. To view a copy of this licence, visit http://creativecommons.org/licenses/by/A.0/. The Creative Commons Public Domain Dedication waiver (http://creativecommons.org/publicdomain/zero/1.0/) applies to the data made available in this article, unless otherwise stated in a credit line to the data.

<sup>\*</sup>Correspondence: hanf8876@zju.edu.cn

<sup>&</sup>lt;sup>1</sup>Weiwei Kong and Yaomin Wang contributed equally to this work. Kidney Disease Center, the First Affiliated Hospital, Zhejiang University School of Medicine; Key Laboratory of Kidney Disease Prevention and Control Technology, Zhejiang Province; National Key Clinical Department of Kidney Diseases; Institute of Nephrology, Zhejiang University; Zhejiang Clinical Research Center of Kidney and Urinary System Disease, No.79, Qingchun Road, Shangcheng District, Hangzhou, Zhejiang, China

thrombocytopenia, hemolysis, and proteinuria or hematuria. The pathology of SSc-TMA shows abnormalities in the wall of arterioles and capillaries which eventually leads to microvascular thrombosis [2–4].

The occurrence of SSc-TMA is infrequent and SSc-TMA accompanied with overlap syndrome is even rare. Here we reported a case of SSc-TMA in a patient with overlap syndrome of SSc, SLE and PM. Informed written consent was obtained from the patient for the publication of this case report and its accompanying images.

# **Case presentation**

A 21-year-old female patient was first admitted for high fever, swelling and pain in the lower limbs. Physical examination revealed that she had swollen knee joints, stiff skin, Raynaud's phenomenon in the fingertips, and normal blood pressure. Routine blood examination showed white blood cell count of  $3.7 \times 10^9$ /L with 70.3% neutrophilic granulocyte and hemoglobin 102 g/L. Her C-reactive protein was 17.2 mg/L. Her antinuclear antibodies (ANA) test was positive, with positive antibodies of anti-Scl-70, anti-SSA, and anti-Ro-52. She also had low complement and normal serum creatinine of 68 µmol/L. Her chest computerized tomography (CT) showed infection in the lobe of the right middle lung. She was administered antibiotics, immunoglobulin, methylprednisolone 40 mg/day, and rituximab 100 mg twice (interval period of 1 week). After treatment, her symptoms were relieved and she was discharged. Two weeks after being discharged, she complained of gross hematuria accompanied by nausea, vomiting, backache, and decreasing urine volume. Then she was re-admitted.

Physical examination at her second admission revealed that she had swollen knee joints, stiff skin, and mild symmetrical edema in the lower limbs. No weakness of the muscles. The pulmonary and cardiac tests showed no pathological findings. The blood pressure was 141/101 mmHg.

Her blood routine analysis showed a hemoglobin level of 42 g/L, platelet count of  $24*10^9$ /L, and reticulocyte of 20.68%. Her biochemical analysis showed that her serum creatinine was  $118 \mu \text{mol/L}$ , which rapidly increased to  $424 \mu \text{mol/L}$  in 2 days. She had normal aminotransferases, creatine kinas 353 U/L, creatine kinas-MB 57 U/L, total bilirubin 84.7umol/L, indirect bilirubin 65.3umol/L, and lactic dehydrogenase 1712 U/L. Her urinalysis showed albumin +, red blood cells 20/ul, occult blood +++, proteinuria creatinine ratio 86.83 mg/g. She had normal C-reactive protein but high erythrocyte sedimentation rate of 55 mm/h, low complement 4 (C4) 0.04 g/L and complement 3 (C3) 0.28 g/L, low plasma complements H factor (CHF)

Page 2 of 6

concentration 135.63 ng/ml (reference range 210–452.5 ng/ml), and negative anti-CHF antibody. She had positive ANA 1:1000 with anti-Scl-70 +, anti-SSA +, anti-Ro-52 +, and anti-dsDNA-. She had normal activity of ADAMTS13 (74.2%, reference range 68–131%), negative anti-ADAMTS13 antibody, positive Coomb's test, and 6–11% fragmented red blood cells in peripheral blood.

Her pulmonary CT showed a small-sized pericardial effusion without obvious pulmonary interstitial change. Her heart echo showed pulmonary hypertension and her urinary ultrasound revealed decreased blood flow signal in both kidneys.

Renal, skin, and muscle biopsies were performed after her recovery from anemia and thrombocytopenia. Her skin biopsy showed reticulodermal keratosis, local basal cell proliferation, tpigmentation of the basal layer, disappearance of epidermal protrusion, proliferation of small blood vessels, and proliferation of collagen fiber in the superficial dermis. The above data met with pathology changes of scleroderma skin. Her muscle biopsy showed the pathology change of inflammatory myopathy. Her renal biopsy showed TMA changes in the kidney. The walls of the renal arterioles were thickened due to endothelial edema and endometrial fibrosis. The renal arterioles' lumen was diffusely narrow and occluded. The glomerulus capillary loops were diffusely narrow and the glomerulus showed diffused ischemia. Electron microscopy showed occlusion of the vascular lumen, widening of the basement membrane, and the diffused fusion of the foot process (Fig. 1).

Her diagnoses were overlap syndrome of SSc, SLE and PM, and secondary TMA caused AKI. She was treated with glucocorticoids (methylprednisolone 500 mg/day for 3 days, then prednisone with gradually tapered dose), rituximab 500 mg twice with 2 weeks' interval, renin-angiotensin system inhibitors, and sildenafil. Also, she was administered emergency hemodialysis (HD) and plasma exchange (PE) for 9 times. After the above treatment, her anemia and thrombocytopenia were quickly recovered. Her sedimentation rate and complement became normal. However, her renal function did not recover and she was switched to peritoneal dialysis (PD) before discharge. At discharge, we added mycophenolate mofetil (250 mg twice per day) and hydroxychloroquine (200 mg twice per day) to maintain the immunosuppressive treatment. Two months after being discharged, her serum creatinine decreased to 292 µmol/L and her urine volume increased to 1200 ml per day. Then, she stopped peritoneal dialysis. Her serum creatinine decreased to 109 µmol/L 8 months after her first admission.

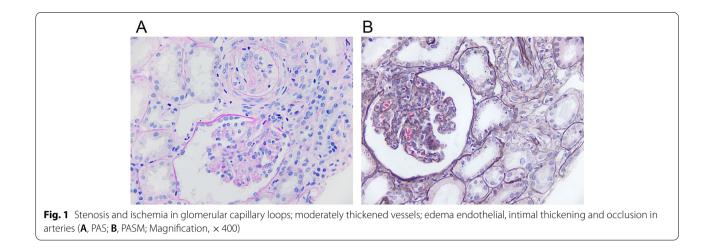

# **Discussion and conclusions**

Overlap syndrome is an infrequent systemic autoimmune disease with an overlapping feature of at least two CTDs [1]. In the current case, the patient was diagnosed with an overlap syndrome of SSc, SLE, and PM based on the corresponding classification criteria. The patient exhibited sclerodactyly and Raynaud's phenomenon during her first admission accompanied by the positive anti-Scl-70 antibody. According to the 2013 European League Against Rheumatism (EULAR)/American College of Rheumatology (ACR) classification criteria for SSc, the patient got a total score of 10 and can be diagnosed as SSc [5]. Her skin biopsy also supported the diagnosis of SSc. In addition, the patient presented fever, leukopenia, hemolysis, pericardial effusion, musculoskeletal joint involvement, low C3, and low C4. Based on the 2019 EULAR/ACR classification criteria for SLE, the patient got a total score of 21 and reached the criteria for SLE [6]. The diagnosis of PM mainly depended on elevated serum levels of creatine kinase, and perifascicular atrophy in muscle biopsy. The patient was graded based on the 2017 EULAR/ACR classification criteria for idiopathic inflammatory myopathies (IIM) and got a score of 9.2 (8.7 is the cut-off line for diagnosis) [7].

AKI occurred during the treatment period after the diagnosis of the overlap syndrome. All three kinds of primary autoimmunity diseases, PM, SSc, and SLE, can induce AKI. SSc-induced AKI normally presents SRC [8]. The primary pathogenic process is thought to be an injury to the endothelial cells resulting in intimal thickening and proliferation of the renal intralobular and arcuate arteries. The renal biological data in our case supported the diagnosis of SRC and presented as thickened renal arterioles, thrombosis, edema in endothelial cells, fibrous proliferation, and glomerular ischemic changes. SLE is characterized by the dysregulation of the immune system

which consequently results in the formation of immune complex. The immune complex results in the injury to the endothelial cells and the recruitment of immune cells, which is the key mechanism in the development of lupus nephritis [9]. However, in this case, the renal biopsy showed that glomerular immune complex deposition was not obvious and only mild IgM deposition in mesangial areas. Furthermore, no proliferative or membranous changes were observed under light microscope. Thus, based on the renal pathological data, lupus nephritis was not considered. Rhabdomyolysis is a complication of PM, which may lead to acute tubular necrosis with deterioration of renal function [10]. Both clinical tests and renal biopsy of our case did not support the occurrence of rhabdomyolysis, because no extra-high creatine kinase, myoglobinuria, or tubular casts were shown.

The renal pathology in our case was characterized by TMA change. TMA can be observed in a wide spectrum of clinical scenarios, which includes but is not limited to thrombotic thrombocytopenic purpura (TTP), atypical hemolytic uremic syndrome (aHUS), antiphospholipid antibody syndrome, scleroderma renal crisis, drug toxicities, or metabolic disorders [11]. Depending on the causes of TMA, TMA classification includes primary TMA, secondary TMA, and infection-associated TMA [12]. TTP and aHUS are two common types of primary TMA. TTP is associated with a severe deficiency of ADAMTS13. The deficiency of ADAMTS13 leads to the formation of platelet-rich thrombi in the microvasculature. The severe deficiency of ADAMTS13 appearing in TTP is defined as <5-10% of normal protease activity. ADAMTS13 activity >10% can help in the exclusion of TTP diagnosis [13-15]. Our case showed normal ADAMTS13 activity (74.2%) and negative ADAMTS13 antibody. Defects in CFH are the common reason for

	Current case	Case 1	Case 2	Case 3	Case 4	Case 5
Author		Hongrui Dong	Jordana Cheta	Greenberg	Yuki Nanke	Carlos Quereda
Year	I	2020	2017	2001	2000	1991
Age (year)	21	61	50	64	33	47
Gender	Female	Male	Female	Female	Female	Female
CTD	SCC-SLE-PM	SCC-SLE	MCTD	SCC-DM	SCC-SLE-RA	SCC-PM
CTD History	OV.	5y	10y	Oy	7y	2y
Other organs	1	CHF ILD	1	I	DAH	ILD
Renal pathology	Renal pathology Stenosis and ischemia in glomerular capillary loops; moderately thickened vessels; edema endothelial, intimal thickening and occlusion in arrevies	Mucinous edema and "onion bulbs" in interlobular arteries; widened loose layer of glomerular basement membrane	1/9 glomerulus had a thrombus within an affer- ent arteriole; moderately thickened vessels; multiple red cell casts and dilated	Severe thrombotic and mesangiolysis in glomeru- lar; multiple sclerosis or occluded vascular lumen with thrombi; focal tubular	Multiple thrombi in afferent arterioles of glomeruli; fibrous and edematous arteries.	Multiple thrombi in afferent Multiple thrombi in glomerurarterioles of glomeruli; lar capillary loops; endothelial fibrous and edematous proliferation, intimal thicken- ing and thrombi occlusion in arteries.
Treatment	CS, RASI, HD-PD, RTX	CS, CTX, RASI	CS, RASI, HD	CS, RASI, HD	CS, CTX, RASI HD, PE	CTX, RASI, HD-PD
Prognosis	Normal renal function	Death	Normal renal function	Dependent on dialysis	Death	Dependent on dialysis

3
õ
2
$\overline{\mathbf{O}}$
<u>_</u>
$\geq$
Ś
rlap synd
<u>_</u>
5
Ψ
6
n ove
Ś
es
S
g
0
$\triangleleft$
$\leq$
É
$\cup$
Ū
S
$\overline{\mathbf{O}}$
ā
reporte
õ
õ
a di
÷
y of
E
тa
∟
2
5
3
57
~
<b>6</b> 1
<u> </u>
Q

aHUS, which can lead to failure of C3 breakdown and activation of terminal complement pathway. It has been reported that 60% less than normal level of CFH is regarded as a quantitative deficiency in aHUS [14, 16]. The level of CFH concentration in our case was lower than normal reference range but with no meaningful defects, which did not support the diagnosis of aHUS. SLE and SSc, two primary diseases in our case are associated with secondary TMA. Besides classical TMA change, the TMA secondary to SLE and SSc has its pathological characteristics. The TMA secondary to SSc shows the characteristics of vascular endothelial injuries and proliferation on small arterioles [12]. The SLE-induced TMA shows immune complex deposition and complementary activation in the kidney [17]. The renal biopsy data in our case showed obvious vascular endothelial edema and proliferation, but little immune complex or complementary deposition. Thus, we inferred that the TMA changes in this case were secondary to SSc but not SLE.

Glucocorticoids are the first-line treatment for SSc/ SLE/PM overlap syndrome. But the treatment of glucocorticoids in SSc is considered a significant risk factor for SRC irrespective of whether it is medium, high, or prolonged use of low doses [18]. Rituximab (RTX) is an antibody that targets CD20 and treatment with RTX leads to the depletion of B lymph cells [19]. RTX has been considered as a treatment option for SSc to avoid increasing the dosage of glucocorticoids and thus decrease the risk for SRC. In Balazs Odler1's research, patients responded well to the combination treatment with prednisolone and RTX (RTX 500 mg on day 0 and day 14, then administered twice every 3 months). No SRC or significant drop in kidney function was observed during an average follow-up period of 3.4 years [20]. For patients who already get SRC, RTX combined with glucocorticoids can also achieve good response. A recent case reported that a 56-year-old woman with overlap syndrome of SSc and PM developed into SRC. The combination of glucocorticoids and RTX resulted in successful remission [21]. Similarly, glucocorticoids and RTX treatment in our case resulted in good response. We indicated that rituximab could be considered as a treatment option in patients who have high risk for SRC or already with SRC in overlap syndrome. But longterm outcomes after remission remained to be further established.

Our patient showed slow recovery of renal function. According to previous reports, AKI induced by SSc-TMA potentially has a likelihood for the recovery of endogenous renal function [22]. Because PD provides better preservation of residual kidney function (RKF) compared to HD, PD was used in the prolonged AKI period in our case. The hemodynamic status during dialysis in PD is more stable than HD. In addition, the membrane used in hemodialyzers is less biocompatible than peritoneal membrane, leading to RKF loss caused by repeated exposure to inflammatory mediators generated by the extracorporeal circulation [23]. After 2 months of PD, this patient gradually attained the recovery of her renal function and stopped dialysis.

To the best of our knowledge, only five cases of overlap syndrome accompanied with SSc-TMA have been reported in English (Table 1). They showed different prognosis. Two reported cases (case 3 [24] and case 5 [25]) became HD dependent during follow up, two cases (case 1 [26] and case 4 [27]) died because of severe complications of diffused alveolar hemorrhage and heart failure, and one case (case 2 [28]) showed recovery to normal kidney function. The case with good prognosis presented acute tubular necrosis and mild TMA change in renal biopsy. Two dialysis-dependent cases showed severe occluded vascular lumen and even mesangiolysis.

In summary, we reported a rare case of SSc-TMA with overlap syndrome (SCC/SLE/PM). This report provides evidence that renal biopsy and immunology test help to differ causes of AKI in overlap syndrome, make reasonable treatment plans, and effectively predict the prognosis. Furthermore, rituximab can be considered a treatment option in patients who have a high risk for SRC or already presented SRC in overlap syndrome.

### Abbreviations

ADAMTS13: A disintegrin and metalloproteinase with a thrombospondin type 1 motif, member 13; AKI: Acute kidney injury; ACR: American College of Rheumatology; aHUS: Atypical hemolytic uremic syndrome; C4: Complement 4; C3: Complement 3; CHF: Complement H factor; CT: Computerized tomography; CTDs: Connective tissue diseases; DM: Dermatomyositis; EULAR: European League Against Rheumatism; HD: Hemodialysis; IIM: Idiopathic inflammatory myopathies; OS: Overlap syndrome; PD: Peritoneal dialysis; PE: Plasma exchange; PM: Polymyositis; RA: Rheumatoid arthritis; RKF: Residual kidney function; RTX: Rituximab; SRC: Scleroderma renal crisis; SLE: Systemic lupus erythematosus; SSc: Systemic sclerosis; TTP: Thrombotic thrombocytopenic purpura; TMA: Thrombotic microangiopathy.

### Acknowledgements

Not applicable.

### Authors' contributions

WK drafted the manuscript and review the previous article. YW collected the clinical data and followed up with the patients. QZ and HW analyzed the pathology data. JC revised the manuscript. FH was in charge of the diagnosis and the treatment administration for the patients and the final approval of the manuscript. All authors read and approved the manuscript.

### Funding

No funding was obtained for this study.

### Availability of data and materials

All data in the study are included in this published article.

### Declarations

### Ethics approval and consent to participate

The study was approved by the ethical committee of the First Affiliated Hospital, College of Medicine, Zhejiang University in Hangzhou, China.

### **Consent for publication**

Informed written consent was obtained from the patient for the publication of this case report and the accompanying images.

### **Competing interests**

None of the authors has a financial and non-financial competing interest.

Received: 7 July 2021 Accepted: 15 December 2021 Published online: 10 January 2022

### References

- laccarino L, Gatto M, Bettio S, Caso F, Rampudda M, Zen M, et al. Overlap connective tissue disease syndromes. Autoimmun Rev. 2013;12(3):363–73.
- Batal I, Domsic RT, Medsger TA, Bastacky S. Scleroderma renal crisis: a pathology perspective. Int J Rheumatology. 2010;2010;543704.
- Denton CP, Lapadula G, Mouthon L, Müller-Ladner U. Renal complications and scleroderma renal crisis. Rheumatology (Oxford, England). 2009;48(Suppl 3):iii32–5.
- Dolnikov K, Milo G, Assady S, Dragu R, Braun-Moscovici Y, Balbir-Gurman A. Scleroderma renal crisis as an early presentation of systemic sclerosis. Israel Medical Association J. 2020;11(22):722–3.
- van den Hoogen F, Khanna D, Fransen J, Johnson SR, Baron M, Tyndall A, et al. 2013 classification criteria for systemic sclerosis: an American college of rheumatology/European league against rheumatism collaborative initiative. Ann Rheum Dis. 2013;72(11):1747–55.
- Aringer M. EULAR/ACR classification criteria for SLE. Semin Arthritis Rheum. 2019;49(3s):S14–s17.
- Lundberg IE, Tjärnlund A, Bottai M, Werth VP, Pilkington C, Visser M, et al. 2017 European league against rheumatism/American College of Rheumatology classification criteria for adult and juvenile idiopathic inflammatory myopathies and their major subgroups. Ann Rheum Dis. 2017;76(12):1955–64.
- Iliopoulos G, Daoussis D. Renal dysfunction in systemic sclerosis beyond scleroderma renal crisis. Rheumatol Int. 2021.
- 9. Tang Y, Zhang W, Zhu M, Zheng L, Xie L, Yao Z, et al. Lupus nephritis pathology prediction with clinical indices. Sci Rep. 2018;8(1):10231.
- Cucchiari D, Angelini C. Renal involvement in idiopathic inflammatory myopathies. Clin Rev Allergy Immunol. 2017;52(1):99–107.
- Kappler S, Ronan-Bentle S, Graham A. Thrombotic Microangiopathies (TTP, HUS, HELLP). Hematol Oncol Clin North Am. 2017;31(6):1081–103.
- Gallan AJ, Chang A. A new paradigm for renal thrombotic Microangiopathy. Semin Diagn Pathol. 2020;37(3):121–6.
- Joly BS, Coppo P, Veyradier A. An update on pathogenesis and diagnosis of thrombotic thrombocytopenic purpura. Expert Rev Hematol. 2019;12(6):383–95.
- Brocklebank V, Wood KM, Kavanagh D. Thrombotic Microangiopathy and the kidney. Clin J Am Society Nephrology. 2018;13(2):300–17.
- Lin C, Memon R, Sui J, Zheng XL. Identification of biomarkers in patients with thrombotic thrombocytopenic Purpura presenting with large and small ischemic stroke. Cerebrovasc Dis Extra. 2021;11(1):29–36.
- Mittal A, Dijoo M, Aggarwal S, Gulati S. Rituximab to abbreviate plasma exchange in anti-CFH (complement factor H) antibody mediated atypical HUS. Iran J Kidney Dis. 2019;13(2):134–8.
- Almaani S, Meara A, Rovin BH. Update on lupus nephritis. Clin J Am Soc Nephrology. 2017;12(5):825–35.
- Woodworth TG, Suliman YA, Li W, Furst DE, Clements P. Scleroderma renal crisis and renal involvement in systemic sclerosis. Nat Rev Nephrol. 2016;12(11):678–91.
- 19. Freeman CL, Sehn LH. A tale of two antibodies: obinutuzumab versus rituximab. Br J Haematol. 2018;182(1):29–45.

- Odler B, Hebesberger C, Hoeflechner L, Pregartner G, Gressenberger P, Jud P, et al. Effect of short-interval rituximab and high-dose corticosteroids on kidney function in systemic sclerosis: long-term experience of a single Centre. Int J Clin Pract. 2021;75(6):e14069.
- Innami K, Mukai T, Kodama S, Morita Y. Successful treatment using rituximab in a patient with refractory polymyositis complicated by scleroderma renal crisis. BMJ Case Reports. 2017;2017.
- Chrabaszcz M, Małyszko J, Sikora M, Alda-Malicka R, Stochmal A, Matuszkiewicz-Rowinska J, et al. Renal involvement in systemic sclerosis: an update. Kidney Blood Pressure Res. 2020;45(4):532–48.
- 23. Yang Z, Dong J, Yang L. Use of peritoneal Dialysis in acute kidney injury: how far away? Semin Nephrol. 2020;40(5):506–15.
- Greenberg SA, Amato AA. Inflammatory myopathy associated with mixed connective tissue disease and scleroderma renal crisis. Muscle Nerve. 2001;24(11):1562–6.
- Quereda C, Pascual J, Pardo A, Mampaso F, Gonzalo A, Ortuño J. Thrombotic microangiopathic nephropathy in scleroderma and lupus anticoagulant. Nephron. 1991;59(4):651–3.
- Xie X, Wang G, Cheng H, Sun L, Dong H. Scleroderma-associated thrombotic microangiopathy in overlap syndrome of systemic sclerosis and systemic lupus erythematosus: a case report and literature review. Medicine. 2020;99(41):e22582.
- Nanke Y, Akama H, Yamanaka H, Hara M, Kamatani N. Progressive appearance of overlap syndrome together with autoantibodies in a patient with fatal thrombotic microangiopathy. Am J Med Sci. 2000;320(5):348–51.
- Cheta J, Rijhwani S, Rust H. Scleroderma renal crisis in mixed connective tissue disease with full renal recovery within 3 months: a case report with expanding treatment modalities to treat each clinical sign as an independent entity. J Investigative Medicine High Impact Case Reports. 2017;5(4):2324709617734012.

# **Publisher's Note**

Springer Nature remains neutral with regard to jurisdictional claims in published maps and institutional affiliations.

### Ready to submit your research? Choose BMC and benefit from:

- fast, convenient online submission
- thorough peer review by experienced researchers in your field
- rapid publication on acceptance
- support for research data, including large and complex data types
- gold Open Access which fosters wider collaboration and increased citations
- maximum visibility for your research: over 100M website views per year

### At BMC, research is always in progress.

Learn more biomedcentral.com/submissions

