# **CASE REPORT**

**Open Access** 

# To and TAFRO – a cryptic cause of acute renal failure: a case report

N. Shah<sup>1,2\*</sup>, T. Davidson<sup>3</sup>, C. Cheung<sup>4</sup> and K. Keung<sup>1,2</sup>

# Abstract

**Background:** TAFRO syndrome is a rare clinical subtype of idiopathic multicentric Castlemans disease characterised by thrombocytopenia, anasarca, myelofibrosis, renal dysfunction, and organomegaly. Renal involvement is common, sometimes requiring temporary renal replacement therapy. Due to the associated thrombocytopenia, renal biopsies are rarely performed limiting descriptions of the renal histopathology in this condition. This case describes a patient with TAFRO syndrome and the associated renal histology.

**Case presentation:** A 49-year-old Caucasian man presented to a tertiary hospital in Sydney with a six- week history of malaise, non-bloody diarrhoea, progressive shortness of breath, and drenching night sweats. A progressive bicy-topenia and renal function decline necessitating temporary dialysis prompted a bone marrow aspirate and trephine, as well as a renal biopsy respectively. This noted a hypercellular bone marrow with increased granulopoiesis, reduced erythropoiesis, and fibrosis, with renal histology suggesting a thrombotic microangiopathic-like glomerulopathy. Alternate conditions were excluded, and a diagnosis of TAFRO syndrome was made. Glucocorticoids and rituximab were initiated with rapid renal recovery, and normalisation of his haematologic parameters achieved at six months.

**Conclusion:** This case describes an atypical thrombotic microangiopathy as the predominant histologic renal lesion in a patient with TAFRO syndrome. This was responsive to immunosuppression with glucocorticoids and rituximab, highlighting the importance of early recognition of this rarely described condition.

Keywords: Acute renal failure, Kidney biopsy, Case report

# Background

TAFRO syndrome is a rare systemic inflammatory disease characterised by a constellation of symptoms including thrombocytopenia, anasarca, myelofibrosis, renal dysfunction, and organomegaly. Initially described in Japanese patients in 2010, TAFRO is now recognised as a subclass of Human herpesvirus-8 (HHV-8)-negative, idiopathic multicentric Castleman disease (iMCD) [1, 2]. A diagnosis of TAFRO requires the presence of 3 major criteria (anasarca, platelet count <100, and systemic inflammation defined as a temperature >37.5° Celsius or

\*Correspondence: Nasir.Shah@health.nsw.gov.au

<sup>1</sup> Department of Nephrology, Prince of Wales Hospital, Randwick, New South Wales, Australia

Full list of author information is available at the end of the article



a C-reactive protein of > = 0.2 mg/L), 2 of 4 minor criteria (Castleman disease-like features on a lymph node biopsy, reticulin myelofibrosis and/or increased megakaryocytes on bone marrow biopsy, mild organomegaly including hepatomegaly/splenomegaly/enlarged lymph nodes, and progressive renal dysfunction) without any of the exclusion criteria (malignancies, autoimmune disorders, infectious disorders, POEMS syndrome, hepatic cirrhosis, and TTP/HUS) [3]. Although renal dysfunction is seen in about 55% of patients [3], the concurrent thrombocytopenia has commonly served as a relative contraindication to renal biopsy which has limited histologic descriptions of renal pathology in this condition. To our knowledge, there are less than 25 cases of TAFRO with accompanying renal histology which have noted predominantly membranoproliferative glomerulonephritis (MPGN)-like

© The Author(s) 2022. **Open Access** This article is licensed under a Creative Commons Attribution 4.0 International License, which permits use, sharing, adaptation, distribution and reproduction in any medium or format, as long as you give appropriate credit to the original author(s) and the source, provide a link to the Creative Commons licence, and indicate if changes were made. The images or other third party material in this article are included in the article's Creative Commons licence, unless indicated otherwise in a credit line to the material. If material is not included in the article's Creative Commons licence and your intended use is not permitted by statutory regulation or exceeds the permitted use, you will need to obtain permission directly from the copyright holder. To view a copy of this licence, visit http://creativecommons.org/ficenses/by/4.0/. The Creative Commons Public Domain Dedication waiver (http://creativecommons.org/publicdomain/zero/1.0/) applies to the data made available in this article, unless otherwise stated in a credit line to the data.

lesions or thrombotic microangiopathy (TMA)-like glomerulopathy [4]. To our knowledge, this is the first case of TAFRO syndrome described in Australia in a Caucasian man noting a TMA-like glomerulopathy on renal biopsy that was successfully treated with glucocorticoids and rituximab therapy.

# **Case presentation**

A 49-year-old Caucasian man presented to the Emergency Department at a tertiary hospital in Sydney with a 3-week history of generalised malaise, non-bloody diarrhoea, abdominal bloating, shortness of breath on exertion, lower limb pitting oedema, and drenching night sweats. There was no significant past medical history, with no regular medication use. Admission vital signs included a temperature of 37.8 degrees Celsius, a sinus tachycardia with a heart rate of 108 beats per minute, a normal blood pressure of 122/86 mmHg and a respiratory rate of 18 breaths per minute. Physical examination revealed a petechial rash on both lower limbs along with significant pitting oedema to the knees. Abdominal distention and shifting dullness was present without appreciable hepatosplenomegaly. There was no cervical, axillary, or inguinal lymphadenopathy on examination. On laboratory testing, the serum urea was 14.5 mmol/L, creatinine 221umol/L, potassium 6.0 mmol/L, ALP 178 U/L, haemoglobin 102 g/L, platelets 78 X 10^9/L, ESR 75 mm/h, CRP 105 mg/L, INR 1.4, fibrinogen 6.9 g/L, and D-dimer 17.19 mg/L. Urinalysis was bland, with no significant proteinuria (albumin/creatinine ratio 1.1 mg/ mmol), or microscopic haematuria (RBC < 10 X  $10^6$ /L). Hyaline (48,180 X  $10^3$ /L) and granular (494 X  $10^3$ /L) casts were noted on microscopy. A chest x-ray showed bilateral pleural effusions, with otherwise clear lung fields. A non-contrast CT scan of the kidneys, ureters, and bladder showed small volume abdominal ascites with mild splenomegaly (measuring at 15 cm) without abdominal lymphadenopathy or renal tract abnormalities. Stool culture failed to identify an infective cause of diarrhoea.

A peripheral blood film noted microcytic and hypochromic red blood cells without the presence of teardrop poikilocytes, schistocytes, blasts, or other morphologically diagnostic or sinister findings (Fig. 1). No monoclonal paraprotein was found, Parvovirus-B19 serology was negative, and haemoglobin electrophoresis did not suggest the presence of a hemoglobinopathy. Hepatitis B, Hepatitis C, and HIV serology were negative. Aside from a low-titre anti-nuclear antigen antibodies (ANA) of 1:80, serum autoantibodies including antineutrophil cytoplasmic antibodies (ANCA), extractable nuclear antigen antibodies (ENA), and rheumatoid factor were all negative. His progressive, and symptomatic, bicytopenia (haemoglobin 85 g/L, platelets 38 X 10^9/L) requiring intermittent transfusions of packed red blood cells prompted a bone marrow aspirate and trephine. This identified a hypercellular marrow with increased granulopoiesis, reduced erythropoiesis, megakaryocyte clustering and

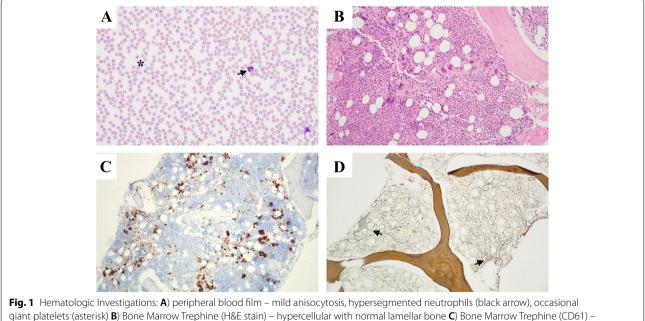

Megakaryocyte clustering and dysplasia. **D**) Bone Marrow Trephine (Reticulin) – consistent with grade 2 fibrosis (black arrows)

dysplasia in association with grade 2 fibrosis (Fig. 1). A subsequent JAK2 V617F, CALR, and MPL mutation analysis was negative. With the renal function deteriorating, a kidney biopsy was performed with simultaneous platelet transfusion. Light microscopy showed mild expansion of the mesangial matrix, with increased endocapillary cellularity of the glomeruli (Fig. 2B), with variable thickening of the capillary walls and patchy double contour changes. There were no thrombi, sclerosing or necrotising lesions. Additionally, there was no tubular atrophy, interstitial fibrosis, or interstitial inflammation, and no features suggestive of an arteritis, vasculitis, or cholesterol emboli (Fig. 2). Congo red staining was negative. Immunofluorescence and C4d staining were unremarkable. The overall appearance of the biopsy was in keeping with an atypical thrombotic microangiopathy. The electron microscopy had significant reprocessing artefact but excluded immunecomplex deposition, and demonstrated an expanded mesangium occupied by swollen cells and diffuse glomerular basement membrane (GBM) thickening. (Fig. 2D). Oligo-anuria with worsening pulmonary oedema prompted the initiation of haemodialysis at a creatinine peak of 531 µmol/L. A whole-body PET scan noted low metabolically active nodal disease above and below the diaphragm (SUV<sub>max</sub> 4.2), diffuse metabolic activity throughout the bone marrow and spleen, as well as pleural effusions, a pericardial effusion and abdominal ascites. A decision was made to forego a lymph node biopsy as the patient already fulfilled criteria for a diagnosis of TAFRO syndrome (meeting all 3 of the major criteria, and 3 of the 4 minor criteria), having excluded other possible haematologic and autoimmune conditions, 2 weeks into his hospital admission. Pulse intravenous methylprednisolone was administered over 3 consecutive days, followed by daily oral prednisolone therapy. Although the HHV8 PCR was negative, the initial Interleukin-6 (IL-6) sample was not collected in the appropriate manner with the repeat sample being sent 1 week after initiation of methylprednisolone. This made the result (< 2.1 pg/mL) difficult to interpret. The renal dysfunction improved rapidly upon steroid initiation, with only 4 sessions of dialysis required during the admission. After 25 days in hospital, and 9 doses of glucocorticoid, the creatinine had improved to 165 µmol/L, with a persistent bicytopenia (Hb 105 g/L, Plts 51 X 10^9/L). After discharge, the patient received 800 mg of intravenous rituximab  $(375 \text{ mg/m}^2)$  administered weekly over 4 weeks, with the prednisolone weaned gradually. Over 6 months of

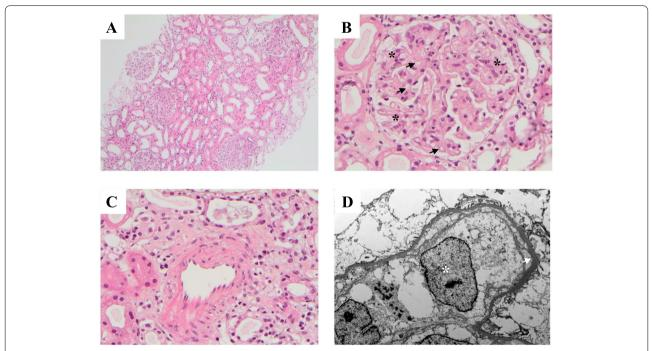

Fig. 2 Renal Biopsy: A) Tubulointerstitium (H&E stain) - no significant interstitial fibrosis, tubular atrophy, or interstitial inflammation. B) Glomerulus (H&E stain) - mild expansion of mesangial matrix with patch endocapillary cellularity (black asterisks) and focal double contours (black arrows). No thrombi, sclerosing lesions, or necrotising lesions. C) Artery (H&E stain) – normal thickness with no fibrointimal hyperplasia or hylanosis. No evidence of arteritis, vasculitis or cholesterol emobli. D) Electron micrograph – swollen mesangial cells (white asterisks) with no electron-dense deposits or abnormal fibrils. Diffuse glomerular basement membrane thickening (white arrow). Tubules, interstitium, and vessels predominantly normal

follow-up, the bicytopenia resolved (Hb 135 g/L, Plts 246 X 10^9/L) and the renal function stabilised with a creatinine of 100–110  $\mu$ mol/L, eGFR 70–75 mL/Min/1.73m<sup>2</sup>, without proteinuria. Repeat testing of VEGF and IL-6 10 months from the initial presentation confirmed elevated levels of 1155 ng/L, and 410.0 ng/L, respectively. Given these results, an IL-6 inhibitor, siltuximab, was initiated.

# **Discussion and conclusions**

This case represents a classic presentation of TAFRO syndrome, which remains an under-recognised condition, particularly in the nephrology field. There are no known biomarkers that are specific for diagnosing TAFRO making the diagnosis one of exclusion. Despite more than 50% of TAFRO cases describing renal dysfunction as a principal feature, less than 25 cases in the literature have reported the renal histology associated with this disease [4]. Thrombocytopenia has been reported in up to 100% of patients with TAFRO syndrome [5], challenging the safety of performing a renal biopsy. As summarised in a recent literature review, previous cases of renal pathology have reported thrombotic microangiopathy (TMA)-like glomerulopathy and mesangioproiferative-like glomerulonephritis [4]. Similar to these studies this case found TMA-like changes with no evidence of disease chronicity.

Treatment with glucocorticoids and rituximab was successful at inducing remission in this case. Albeit not part of the proposed diagnostic criteria, elevated levels of IL-6 and VEGF are known to be a feature of TAFRO syndrome, have been proposed as evidence supporting the diagnosis, and are considered in treatment decisions [6]. IL-6 is a soluble cytokine with pleiotropic effects across a vast number of biological processes including organ development, acute-phase reactions, inflammation, and cellular immunity, whilst VEGF promotes cell survival, angiogenesis, and vascular permeability [7]. Glucocorticoids are commonly used in the treatment of patients with severe disease, however when used as a single agent relapses are common [8, 9]. IL-6 inhibitors, such as siltuximab and tocilizumab, have the best evidence but neither are licenced by the Therapeutic Goods Administration (TGA) for use in Australia for this indication making treatment with these agents strictly off-label [6, 10]. Other therapies have been adopted from the treatment of standard forms of multicentric Castleman's disease with case reports showing selective proteasome inhibitors, and anti-CD-20 treatments such as Rituximab capable of inducing disease remission in patients with TAFRO syndrome [11, 12]. Traditional chemotherapeutic agents are generally avoided due to their increased toxicity, and frequent relapses. As the exact pathogenesis of TAFRO is not fully understood, the most appropriate targeted therapy remains unclear. As more research is done looking for a unifying model of the underlying pathogenesis, a more detailed understanding of this condition will shed light into the efficacy of various treatment regimens.

The importance of this case lies in its ability to add to the otherwise limited description of renal histology in patients with TAFRO syndrome. In this case, an atypical TMA-like glomerulopathy was noted on renal biopsy. Treatment with immunosuppression, as demonstrated by this case, can be highly effective in inducing disease remission highlighting the importance of early recognition and treatment.

#### Abbreviations

ANA: Anti-nuclear antigen antibodies; ANCA: Antineutrophil cytoplasmic antibodies; eGFR: Estimated glomerular filtration rate; ENA: Extractable nuclear antigen antibodies; GBM: Glomerular basement membrane; Hb: Haemoglobin; HHV8: Human herpesvirus-8; IL-6: Interleukin-6; IMCD: Idiopathic multicentric Castleman disease; MPGN: Membranoproliferative glomerulonephritis; Plts: Platelets; TGA: Therapeutic Goods Administration; TMA: Thrombotic microangiopathy; VEGF: Vascular endothelial growth factor.

#### Acknowledgements

The authors are grateful to the patient and family, for allowing us to share his story. The authors would like to acknowledge Dr. Carol Cheung for her insight and management of the patient, as well as Dr. Trent Davidson for his assistance with preparing the histologic samples.

#### Authors' contributions

NS acquired the patient data and drafted the final manuscript. TD was involved in the preparing and interpreting the renal histology. CC was involved in interpretation of the bone marrow histology. KK substantively revised the manuscript. All authors read and approved the final manuscript.

#### Funding

The authors declare that there was no funding utilised in preparation of this case.

#### Availability of data and materials

Data sharing is not applicable to this article as no datasets were generated or analysed during the current study.

#### Declarations

Ethics approval and consent to participate

Not applicable.

#### **Consent for publication**

Written consent to publish has been received from the patient. A copy of the written consent is available for review by the editor of this journal.

#### **Competing interests**

The authors declare that they have no competing interests.

#### Author details

<sup>1</sup> Department of Nephrology, Prince of Wales Hospital, Randwick, New South Wales, Australia. <sup>2</sup>Faculty of Medicine, University of New South Wales, Kensington, New South Wales, Australia. <sup>3</sup>New South Wales Health Pathology East, Prince of Wales Hospital, Randwick, New South Wales, Australia. <sup>4</sup>Department of Haematology, Prince of Wales Hospital, Randwick, New South Wales, Australia.

Received: 30 September 2021 Accepted: 30 December 2021 Published online: 06 January 2022

#### References

- Kawabata H, Takai K, Kojima M, Nakamura N, Aoki S, Nakamura S, et al. Castleman-Kojima disease (TAFRO syndrome) : a novel systemic inflammatory disease characterized by a constellation of symptoms, namely, thrombocytopenia, ascites (anasarca), microcytic anemia, myelofibrosis, renal dysfunction, and organomegaly : a status report and summary of Fukushima (6 June, 2012) and Nagoya meetings (22 September, 2012). J Clin Exp Hematop. 2013;53(1):57–61.
- Takai K, Nikkuni K, Shibuya H, Hashidate H. Thrombocytopenia with mild bone marrow fibrosis accompanied by fever, pleural effusion, ascites and hepatosplenomegaly. Rinsho Ketsueki. 2010;51(5):320–5.
- Masaki Y, Kawabata H, Takai K, Tsukamoto N, Fujimoto S, Ishigaki Y, et al. 2019 updated diagnostic criteria and disease severity classification for TAFRO syndrome. Int J Hematol. 2020;111(1):155–8.
- Leurs A, Gnemmi V, Lionet A, Renaud L, Gibier JB, Copin MC, et al. Renal pathologic findings in TAFRO syndrome: is there a continuum between thrombotic Microangiopathy and Membranoproliferative glomerulonephritis? A Case Report and Literature Review. Front Immunol. 2019;10:1489.
- Masaki Y, Kawabata H, Takai K, Kojima M, Tsukamoto N, Ishigaki Y, et al. Proposed diagnostic criteria, disease severity classification and treatment strategy for TAFRO syndrome, 2015 version. Int J Hematol. 2016;103(6):686–92.
- Akiyama M, Kaneko Y, Takeuchi T. Tocilizumab for the treatment of TAFRO syndrome: a systematic literature review. Ann Hematol. 2020;99(11):2463–75.
- Fajgenbaum DC, van Rhee F, Nabel CS. HHV-8-negative, idiopathic multicentric Castleman disease: novel insights into biology, pathogenesis, and therapy. Blood. 2014;123(19):2924–33.
- Tsukamoto Y, Hanada N, Nomura Y, Hiki Y, Kasai K, Shigematsu H, et al. Rapidly progressive renal failure associated with angiofollicular lymph node hyperplasia. Am J Nephrol. 1991;11(5):430–6.
- Frizzera G, Peterson BA, Bayrd ED, Goldman A. A systemic lymphoproliferative disorder with morphologic features of Castleman's disease: clinical findings and clinicopathologic correlations in 15 patients. J Clin Oncol. 1985;3(9):1202–16.
- van Rhee F, Wong RS, Munshi N, Rossi JF, Ke XY, Fossa A, et al. Siltuximab for multicentric Castleman's disease: a randomised, double-blind, placebo-controlled trial. Lancet Oncol. 2014;15(9):966–74.
- Khan AA, Siraj F, Bhargava M, Aggarwal S. Successful treatment of multicentric Castleman's disease accompanying myeloma with bortezomib. BMJ Case Rep. 2012;2012.
- Ocio EM, Sanchez-Guijo FM, Diez-Campelo M, Castilla C, Blanco OJ, Caballero D, et al. Efficacy of rituximab in an aggressive form of multicentric Castleman disease associated with immune phenomena. Am J Hematol. 2005;78(4):302–5.

### **Publisher's Note**

Springer Nature remains neutral with regard to jurisdictional claims in published maps and institutional affiliations.

#### Ready to submit your research? Choose BMC and benefit from:

- fast, convenient online submission
- thorough peer review by experienced researchers in your field
- rapid publication on acceptance
- support for research data, including large and complex data types
- gold Open Access which fosters wider collaboration and increased citations
- maximum visibility for your research: over 100M website views per year

#### At BMC, research is always in progress.

Learn more biomedcentral.com/submissions

